Ultrasound of the neck in 7 sweeps

Ultrasound of the neck in 7 sweeps



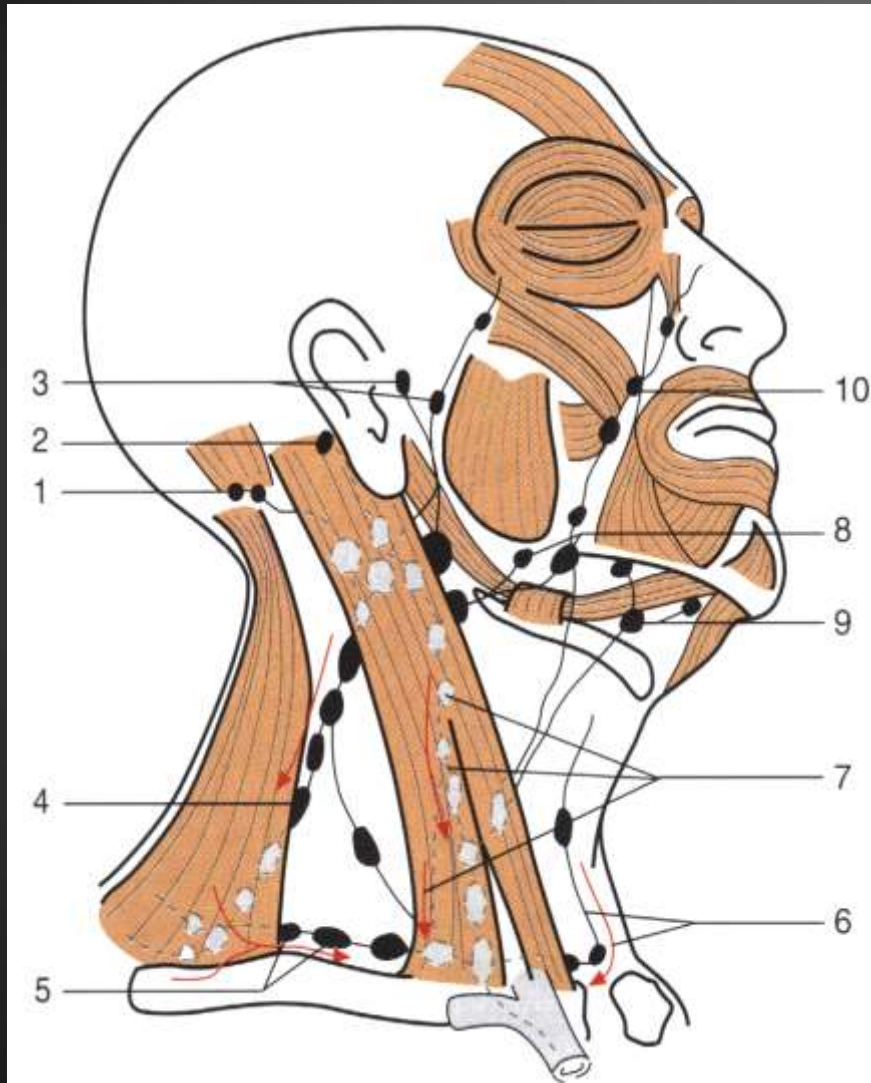

Rouviere



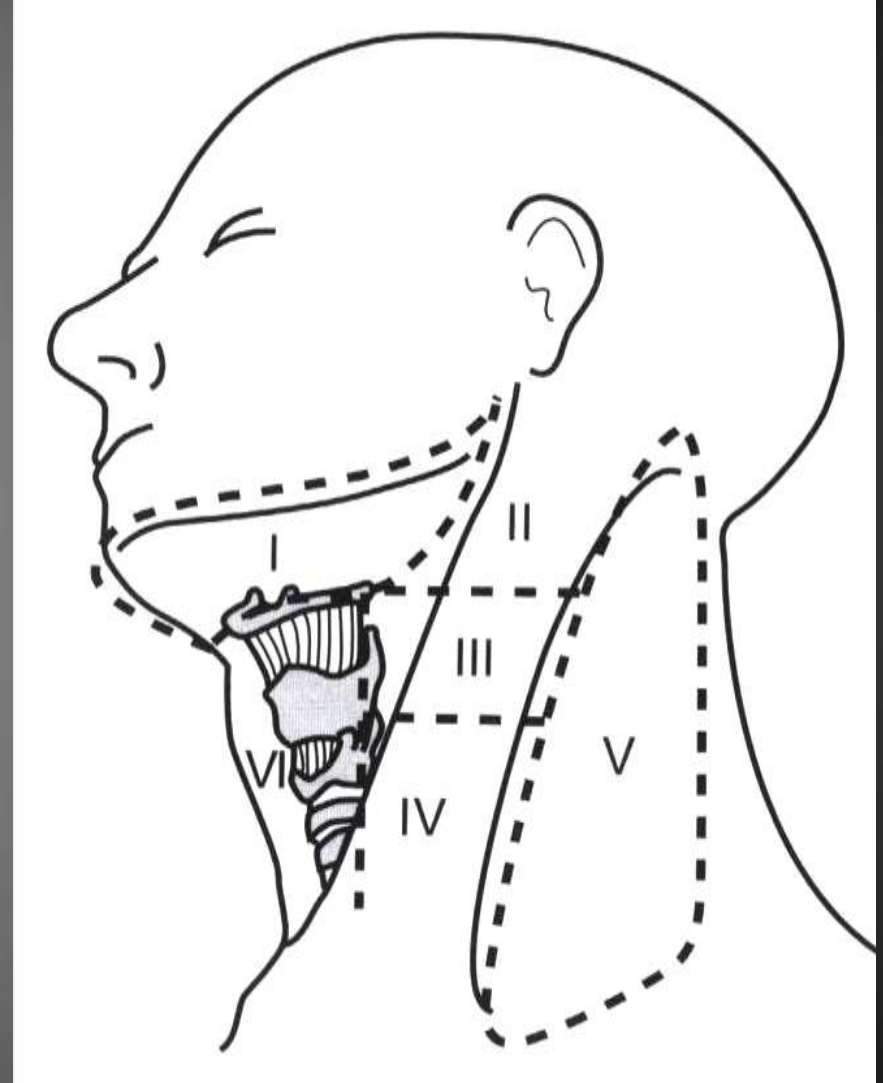

Ultrasound of the neck in 7 sweeps

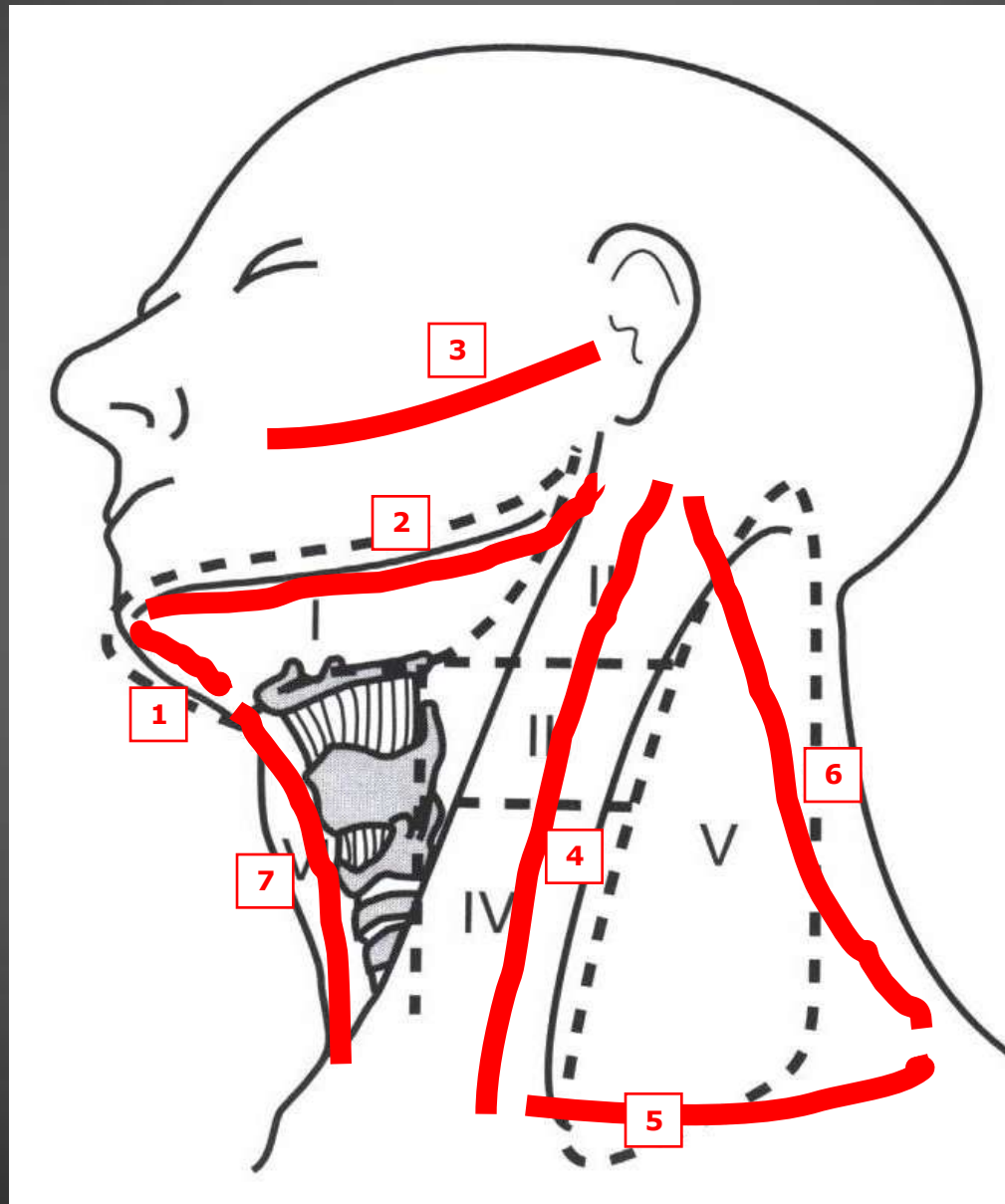

Sweep 1: submental

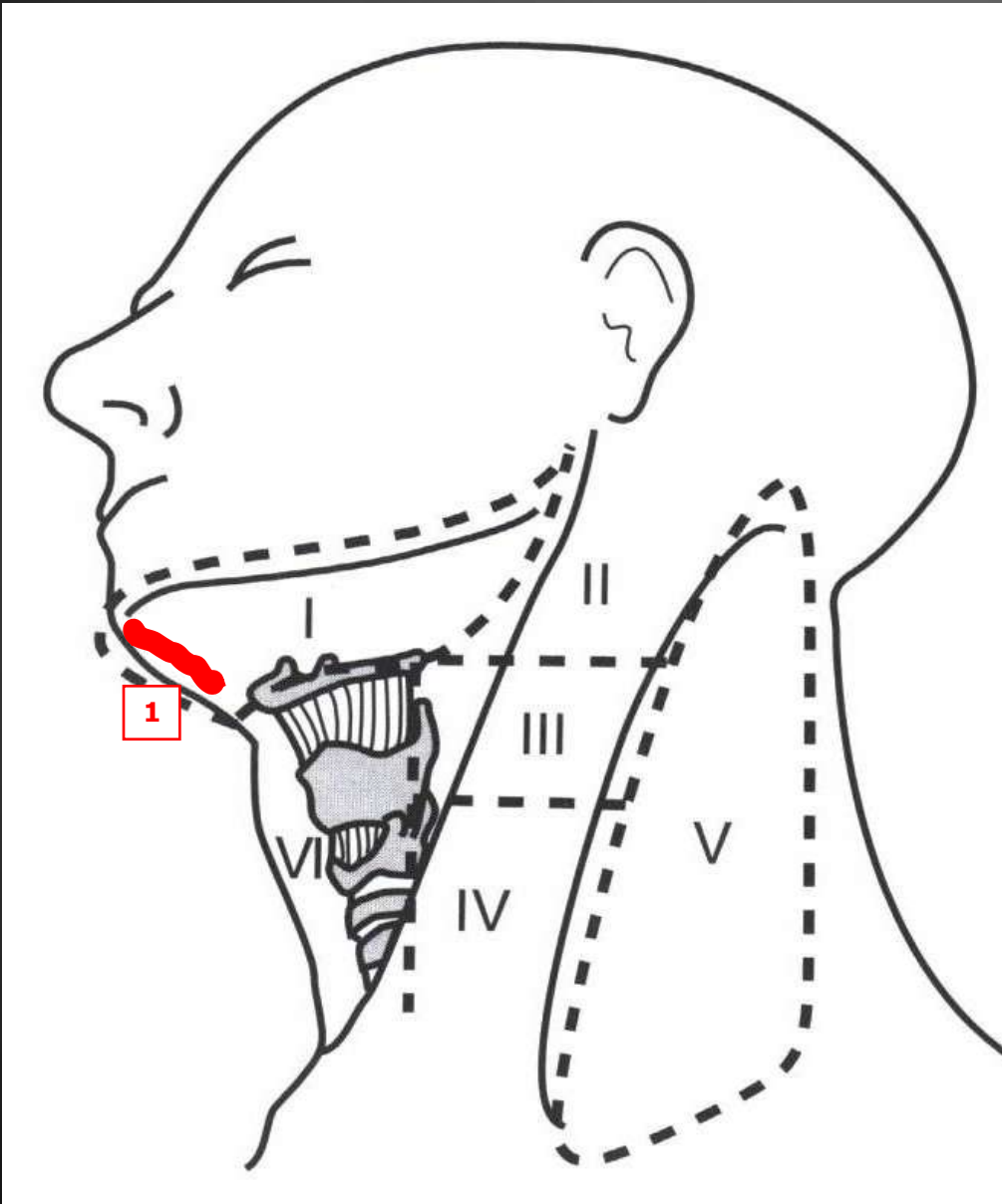

- chin to hyoid
- midline

Sweep 1: submental anatomy



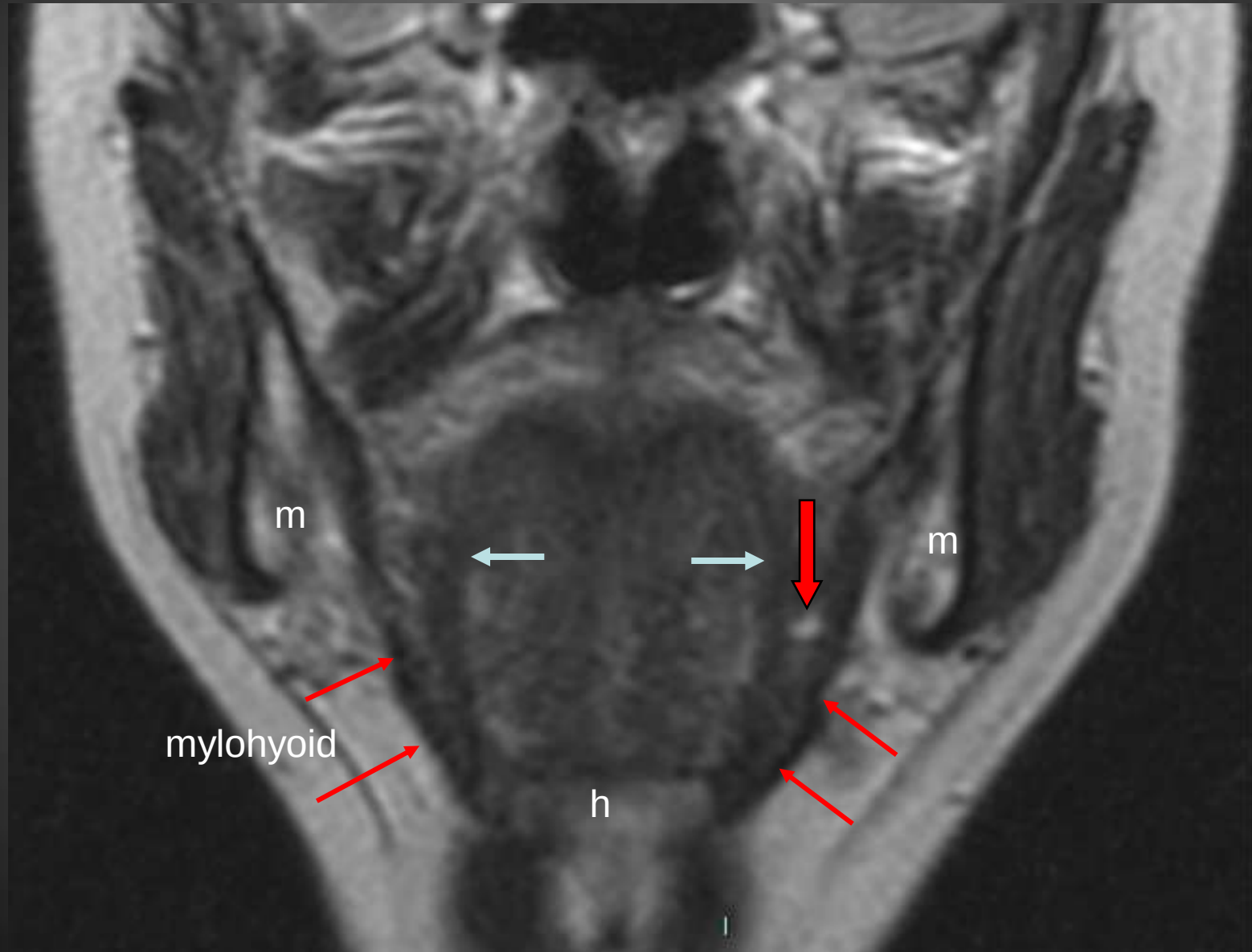

Sweep 1: submental anatomy



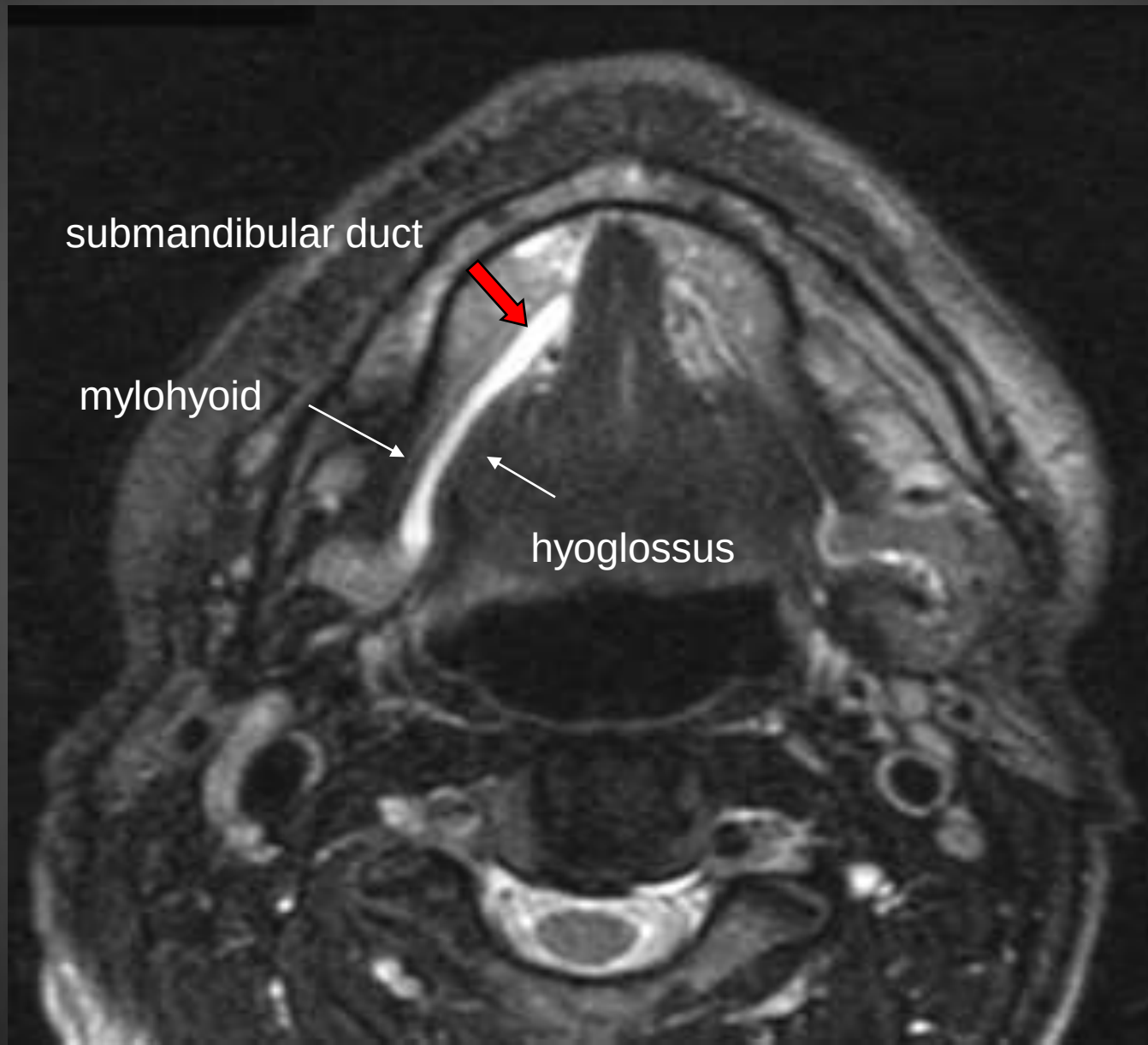

Sweep 1: submental



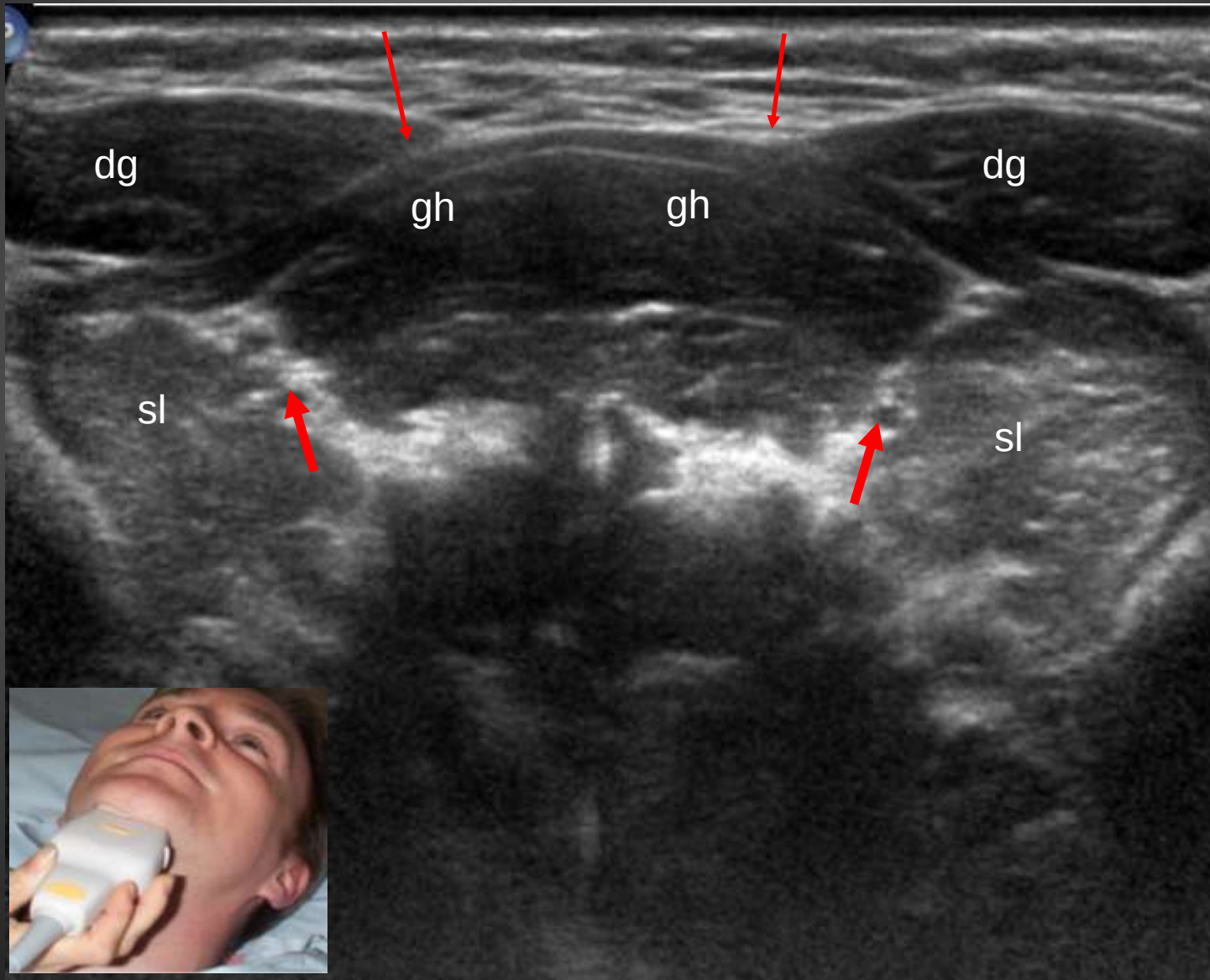

Sweep 1: submental



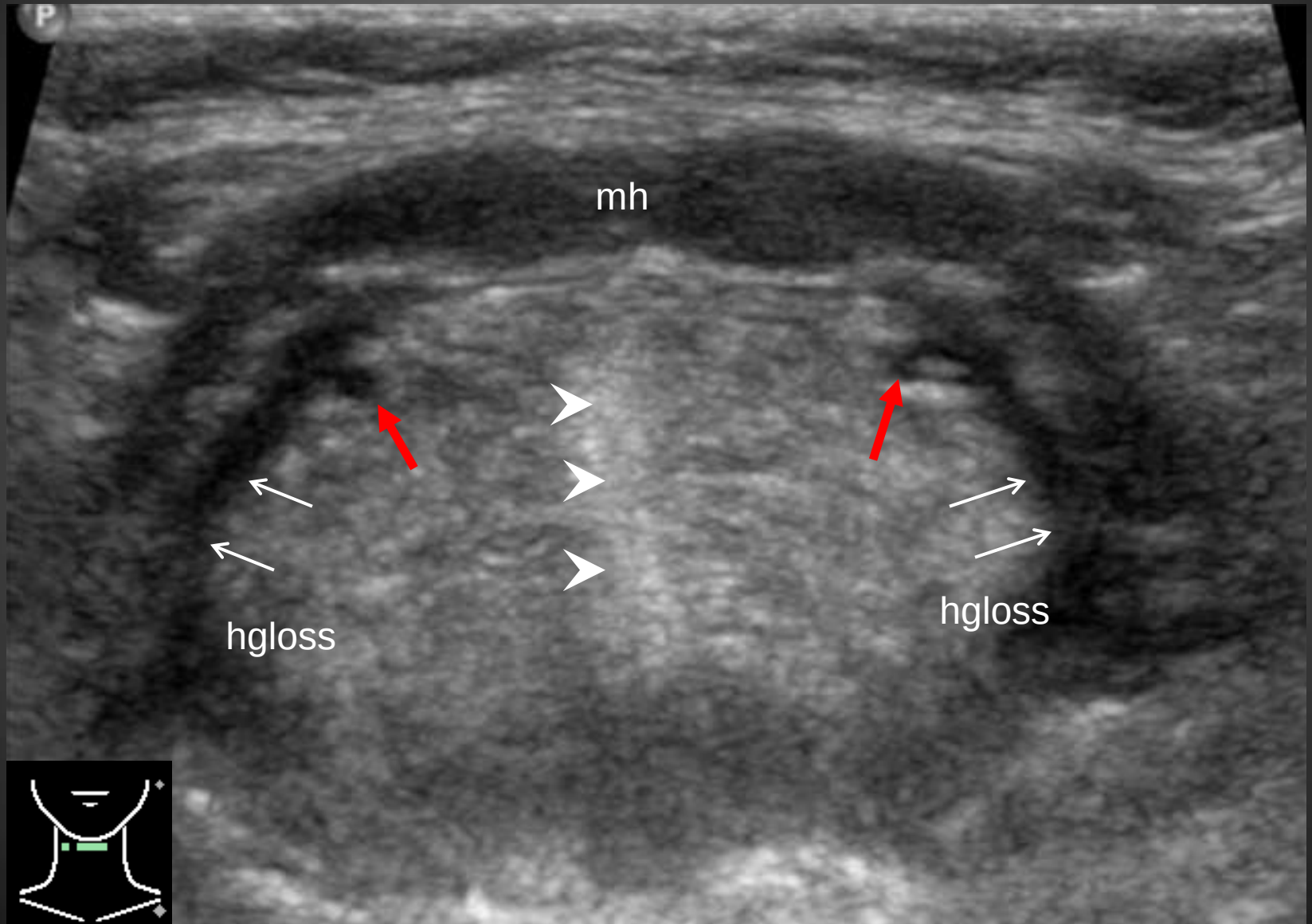

Sweep 1: submental

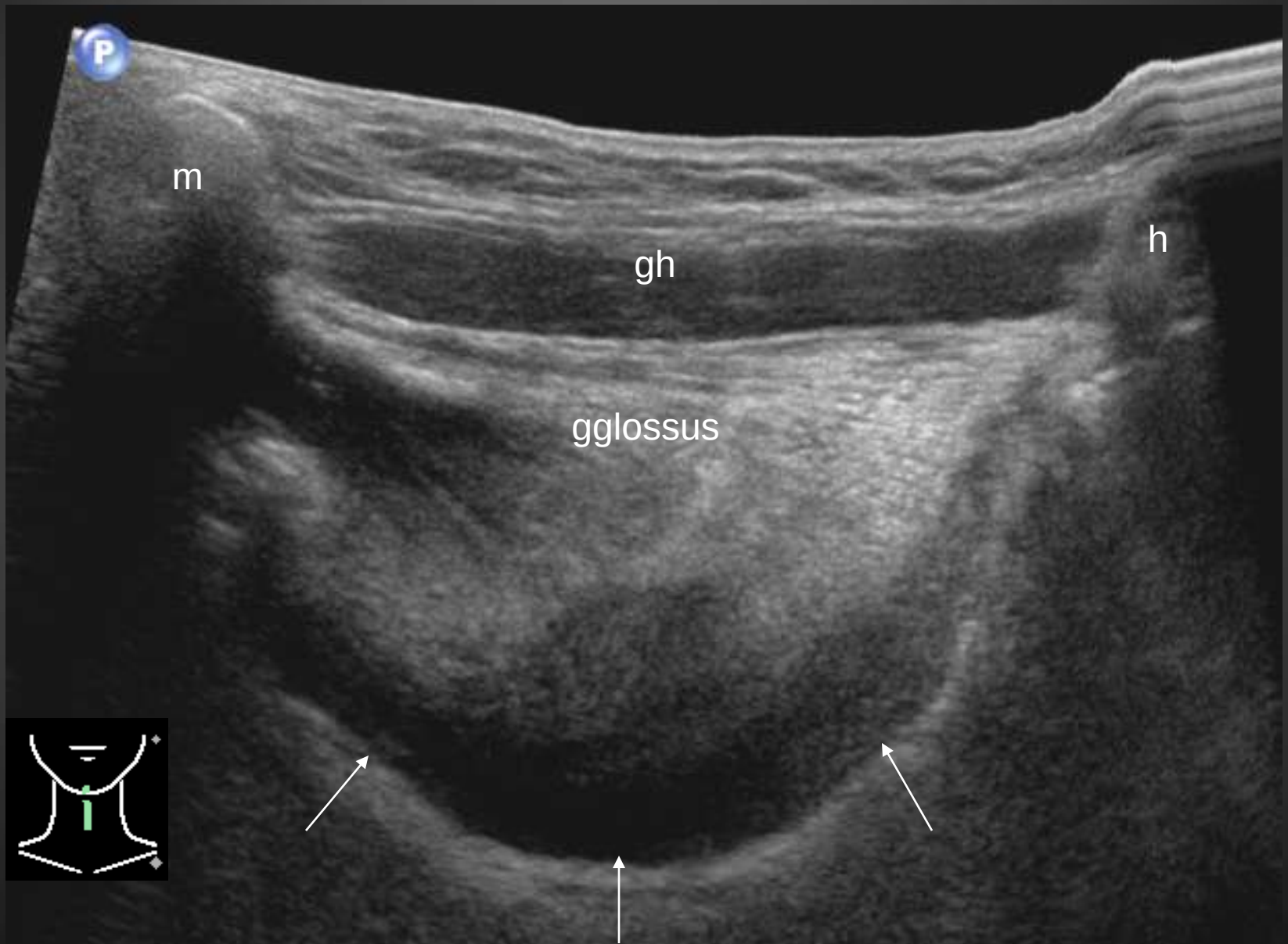

Sweep 2: submandibular

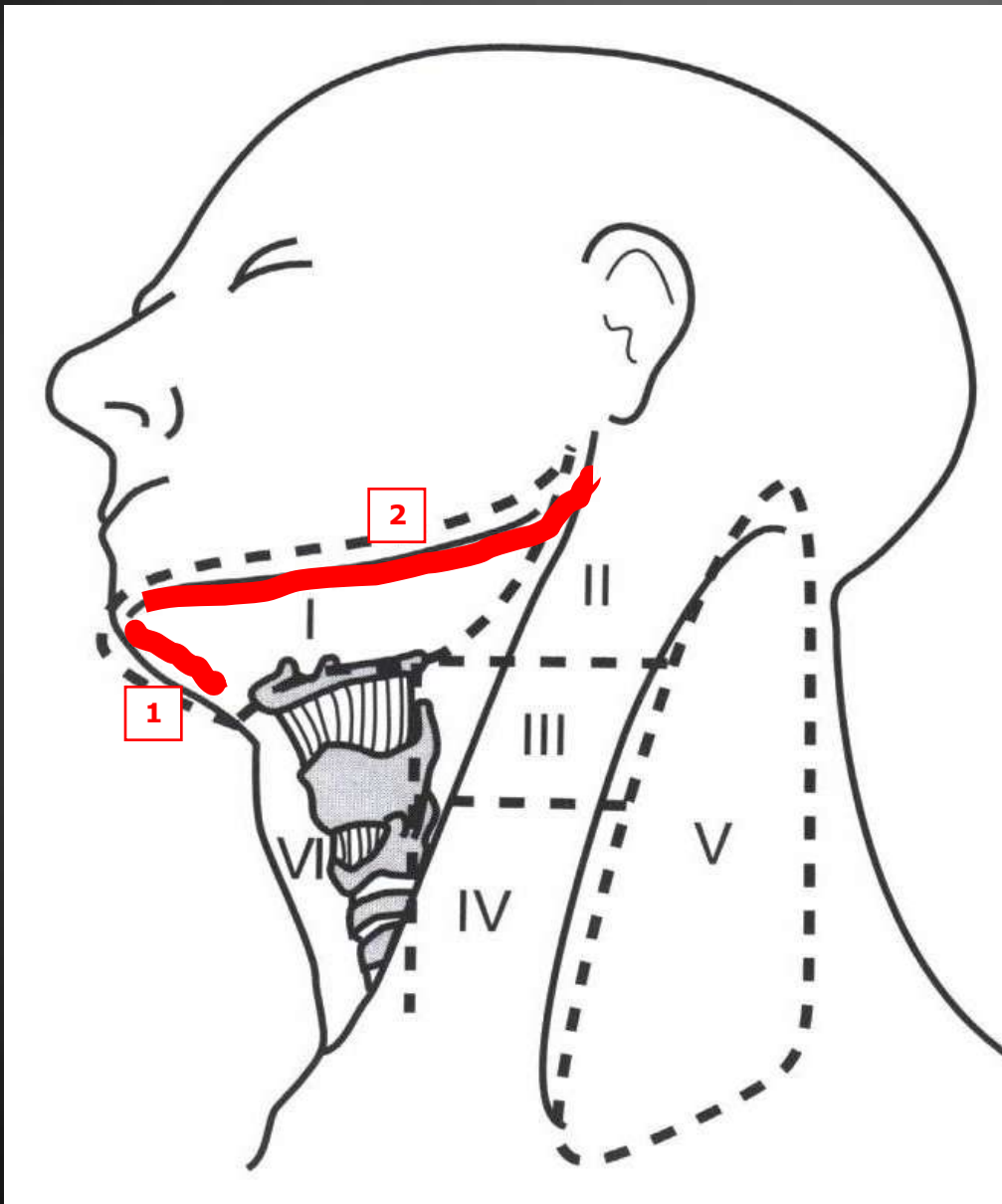

- Chin to angle of mandible
- Follow mylohyoid

Sweep 2: submandibular



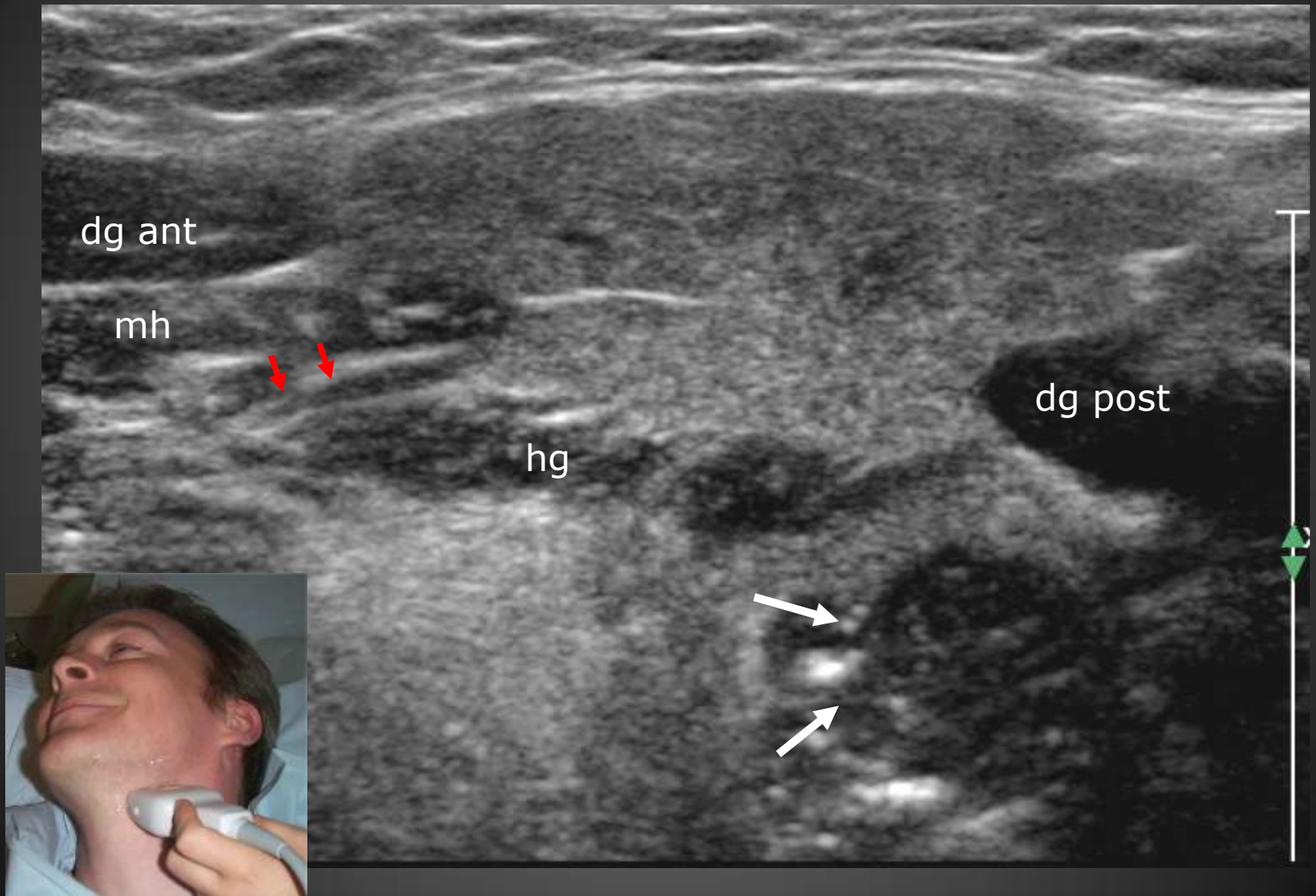

Sweep 2: submandibular



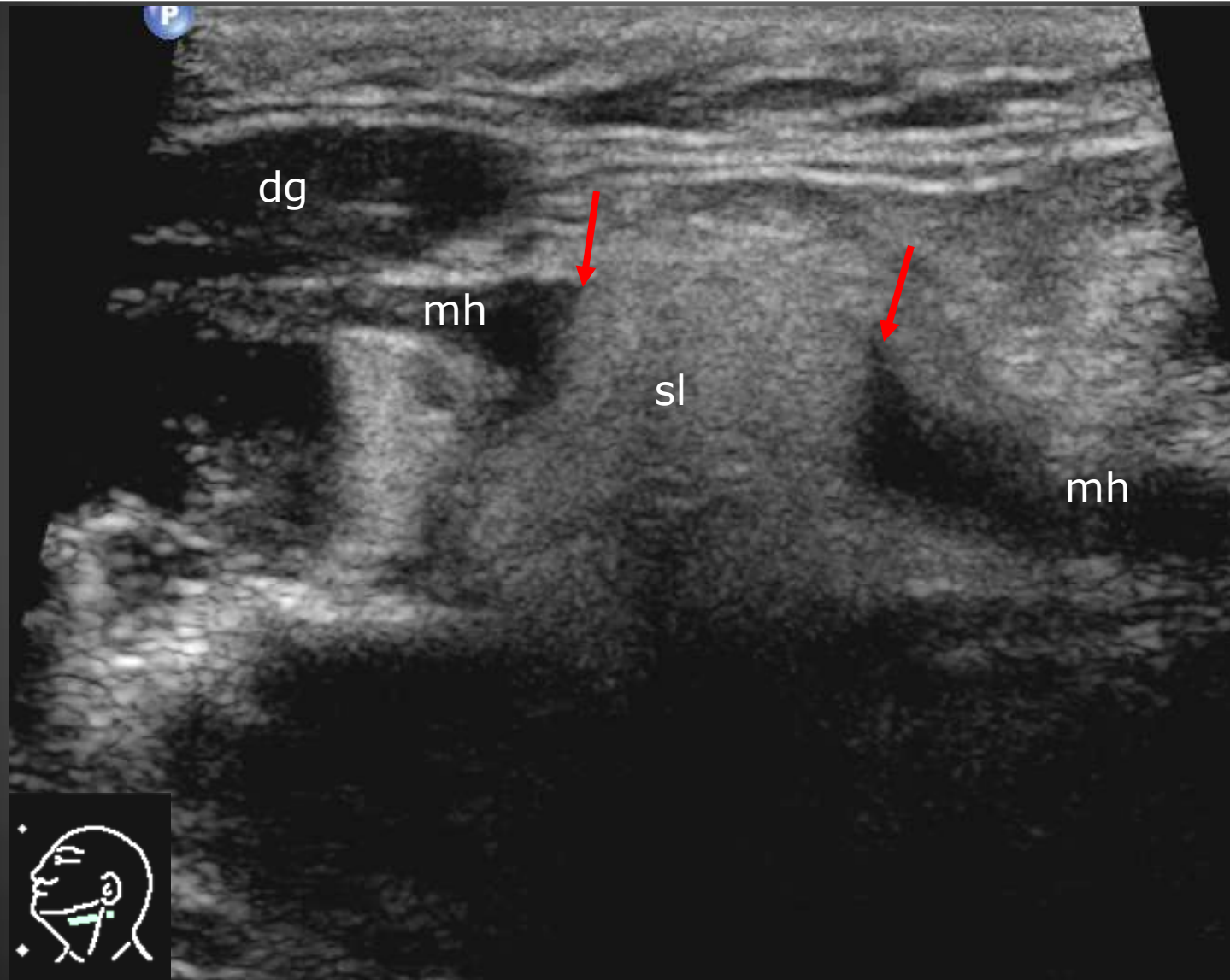

Sweep 2: submandibular



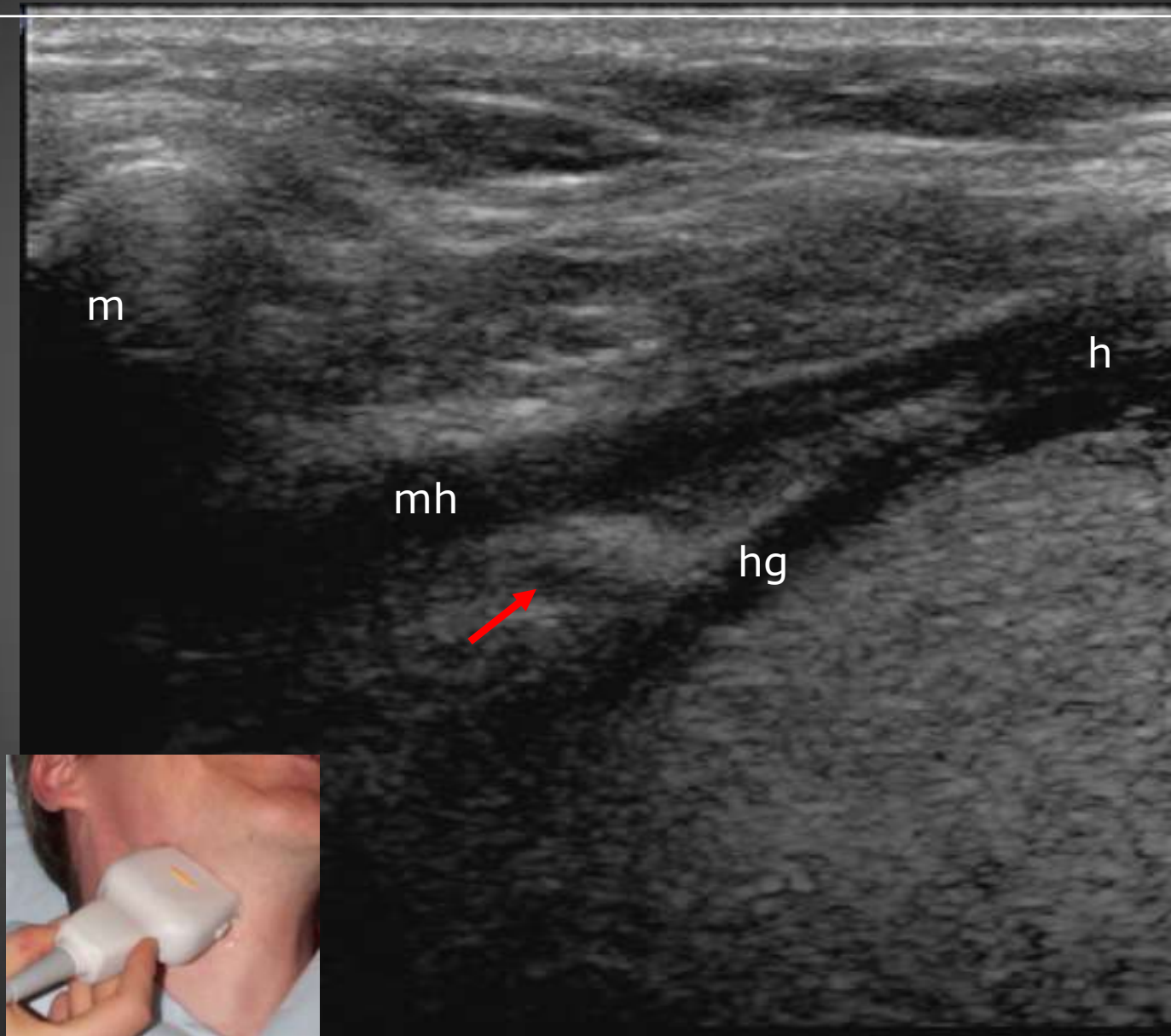

Sweep 3: parotid

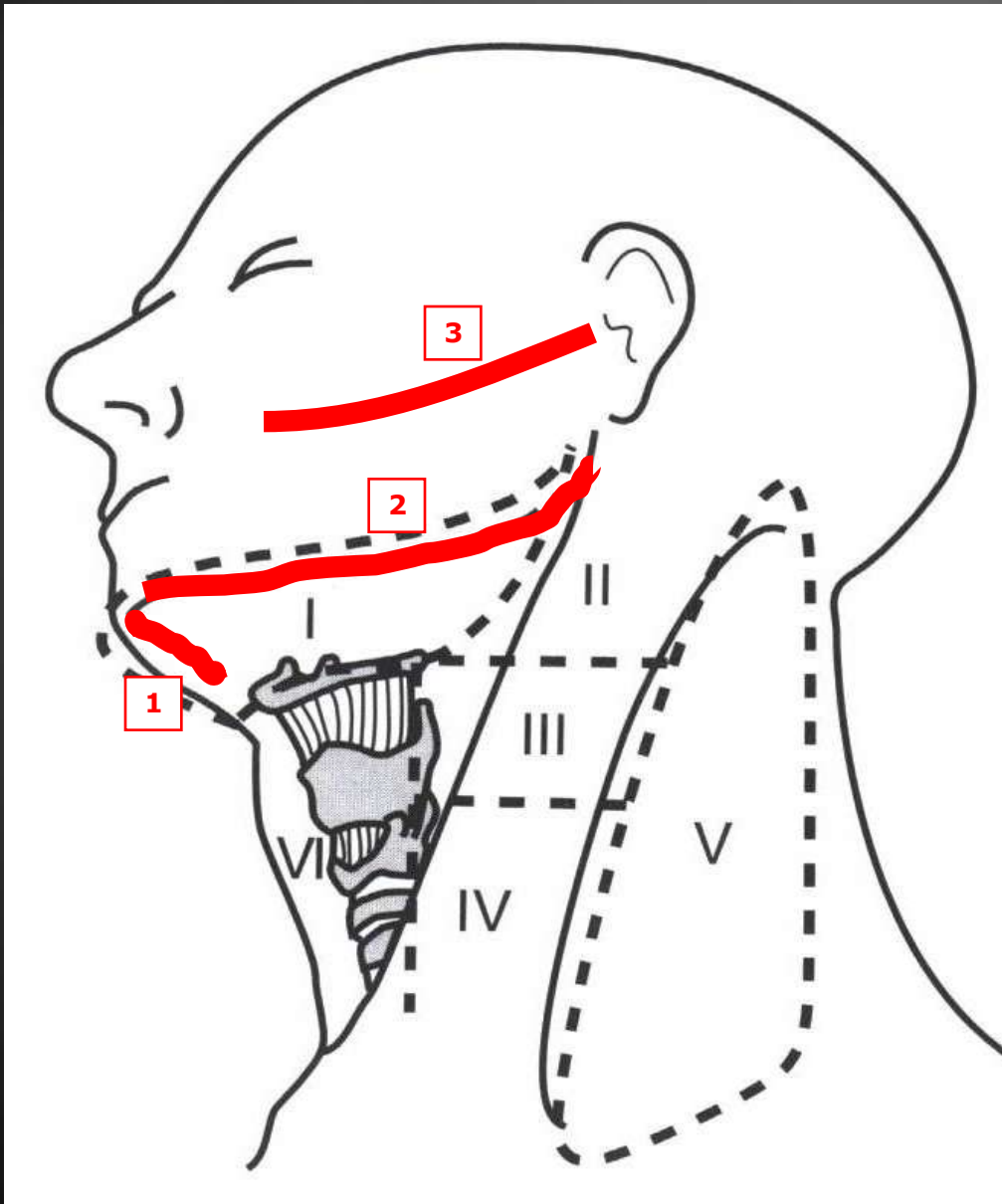

- EAM to angle of mouth
- Follow parotid duct

Sweep 3: parotid anatomy



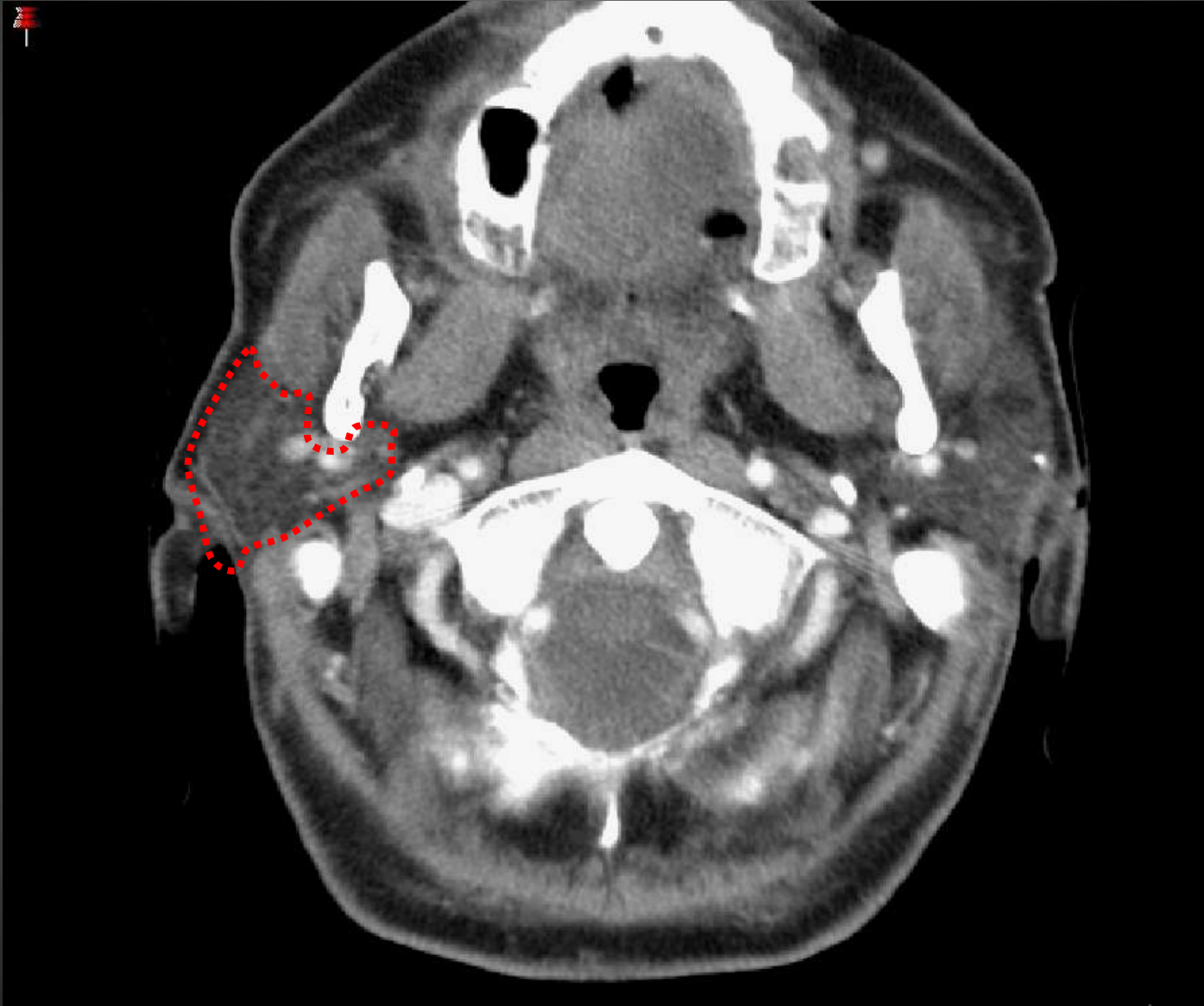

Sweep 3: parotid

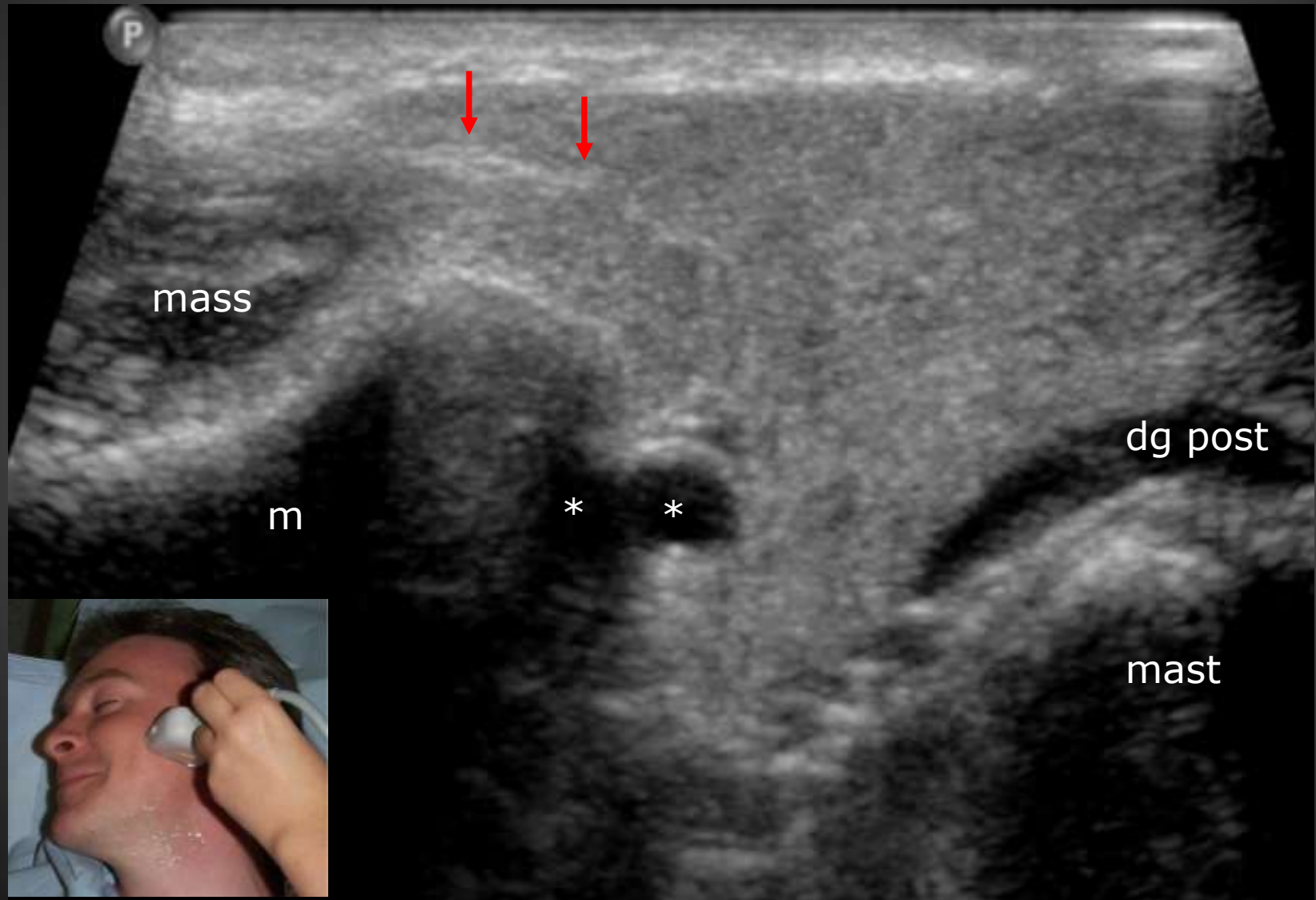

Sweep 3: parotid

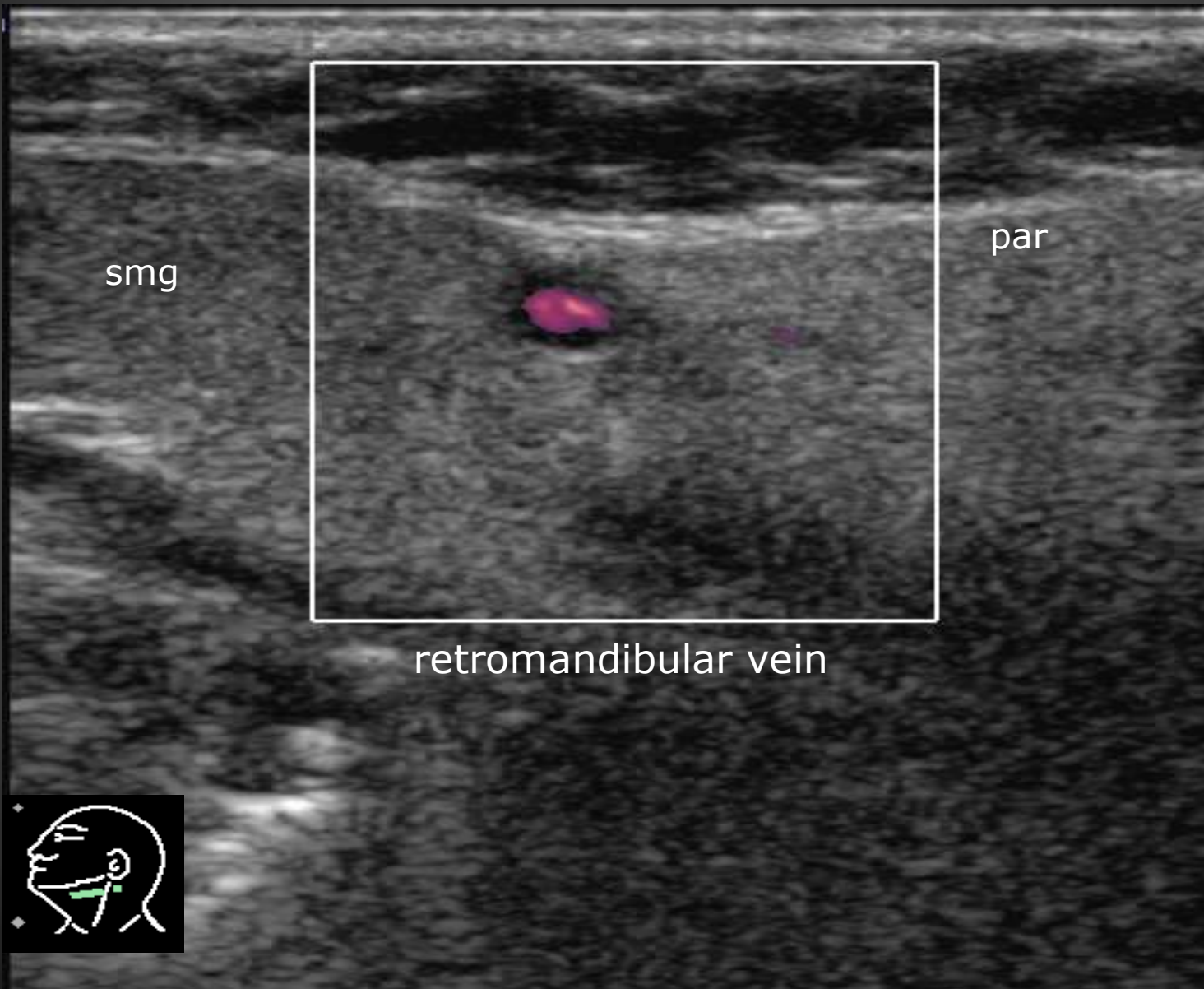

Sweep 3: parotid

buccal fat pad



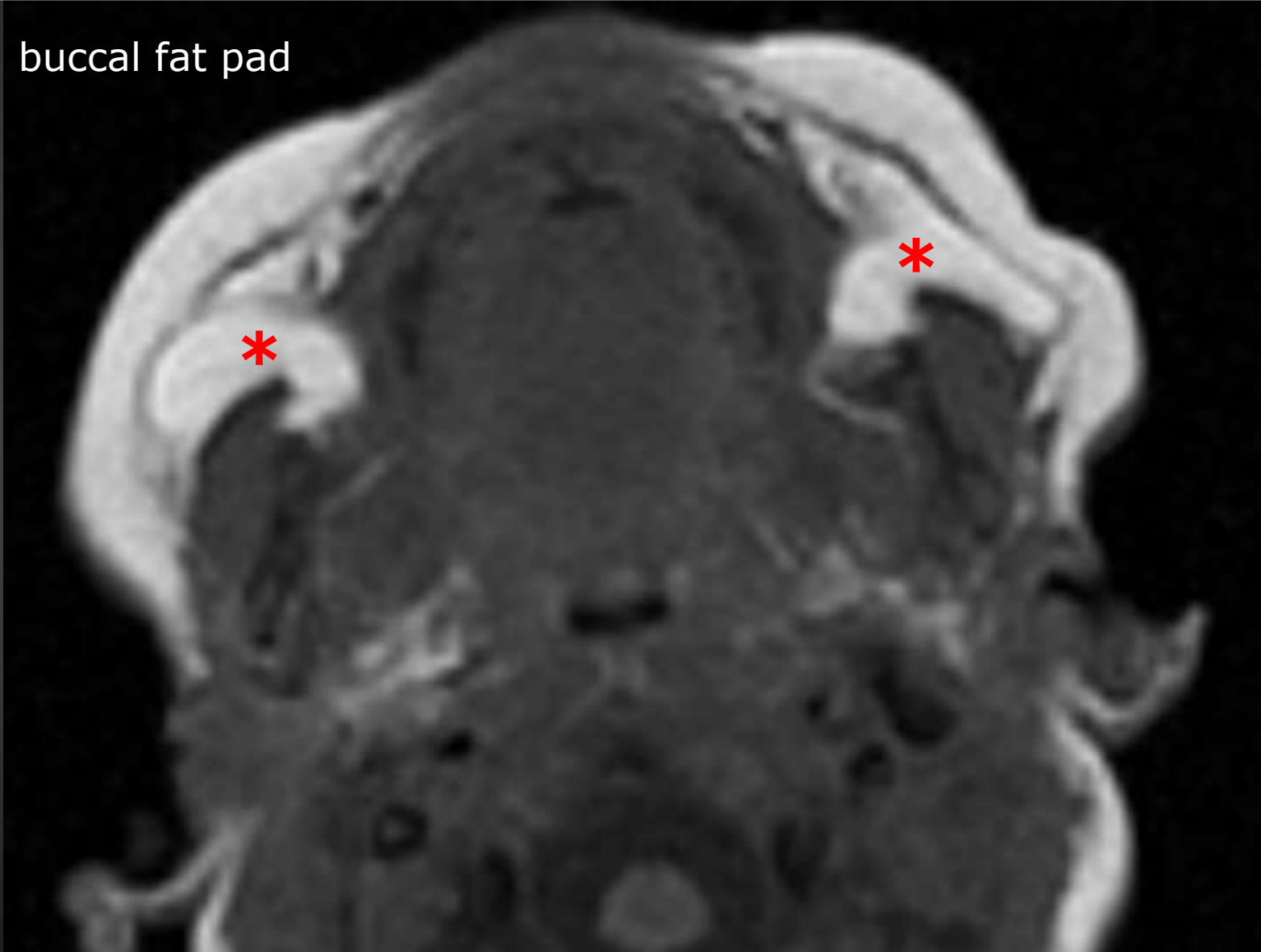

Sweep 3: parotid



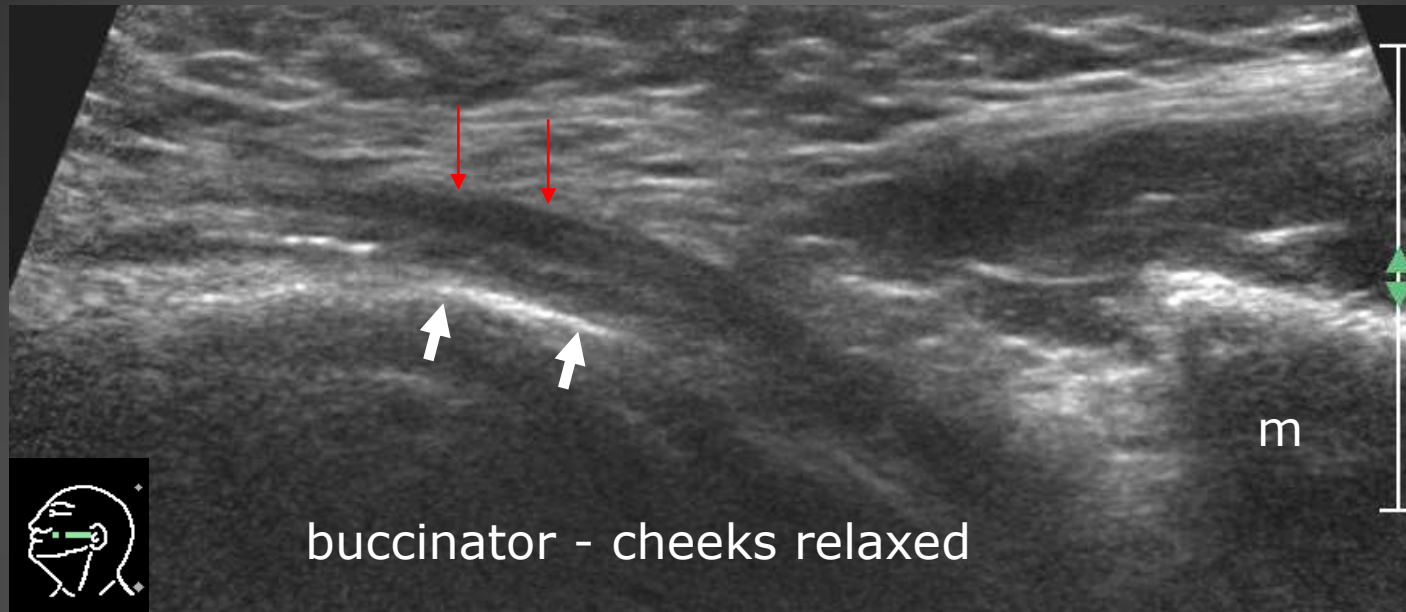

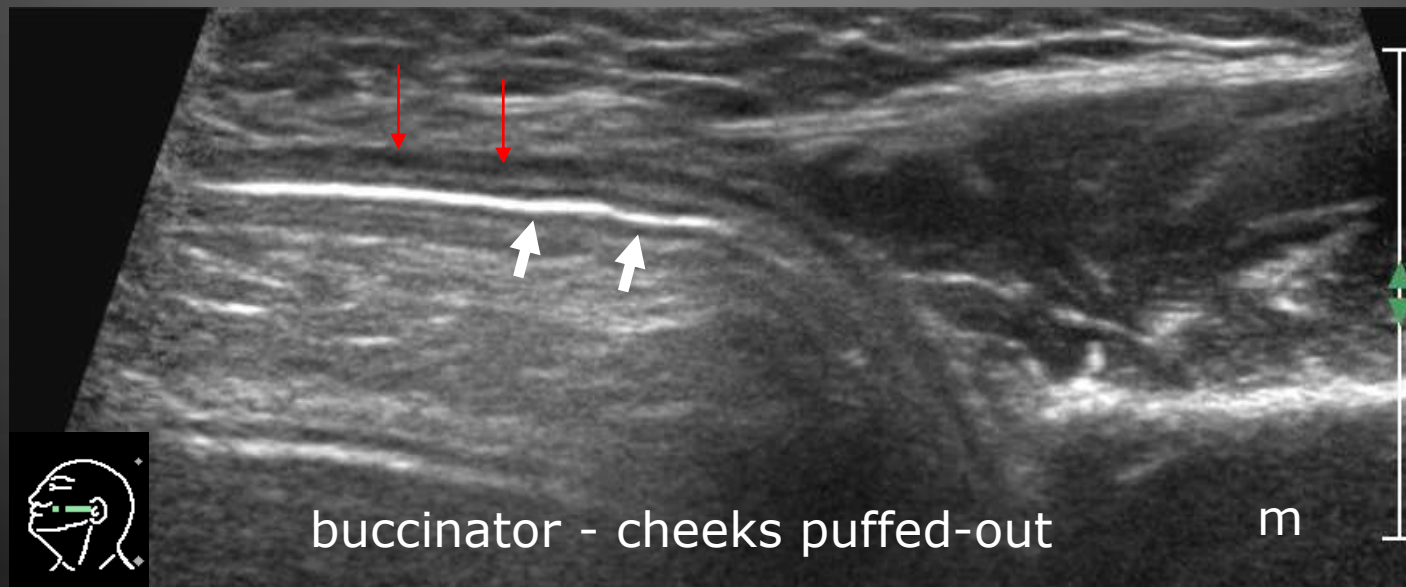

Sweep 3: parotid

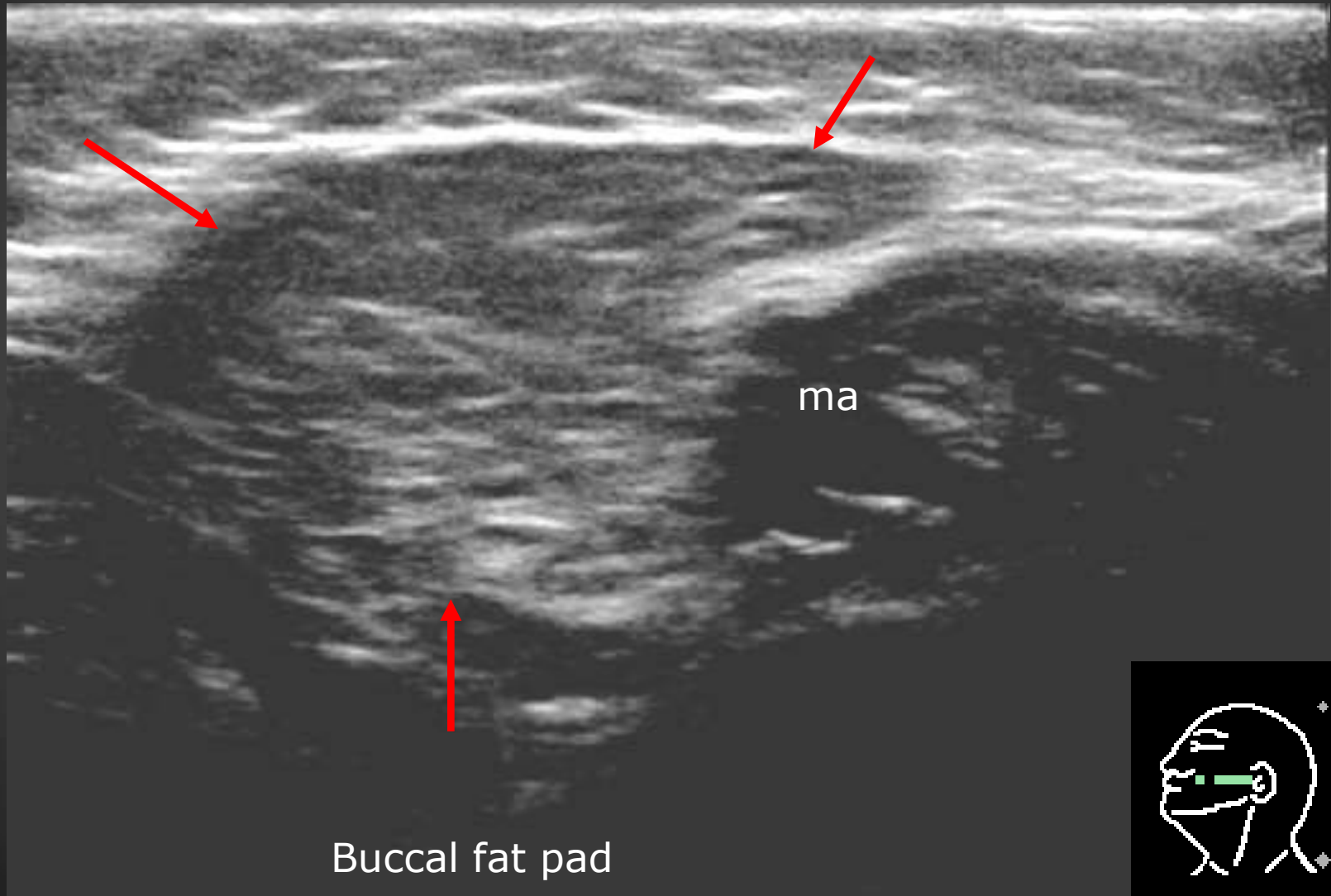

Sweep 4: deep cervical chain



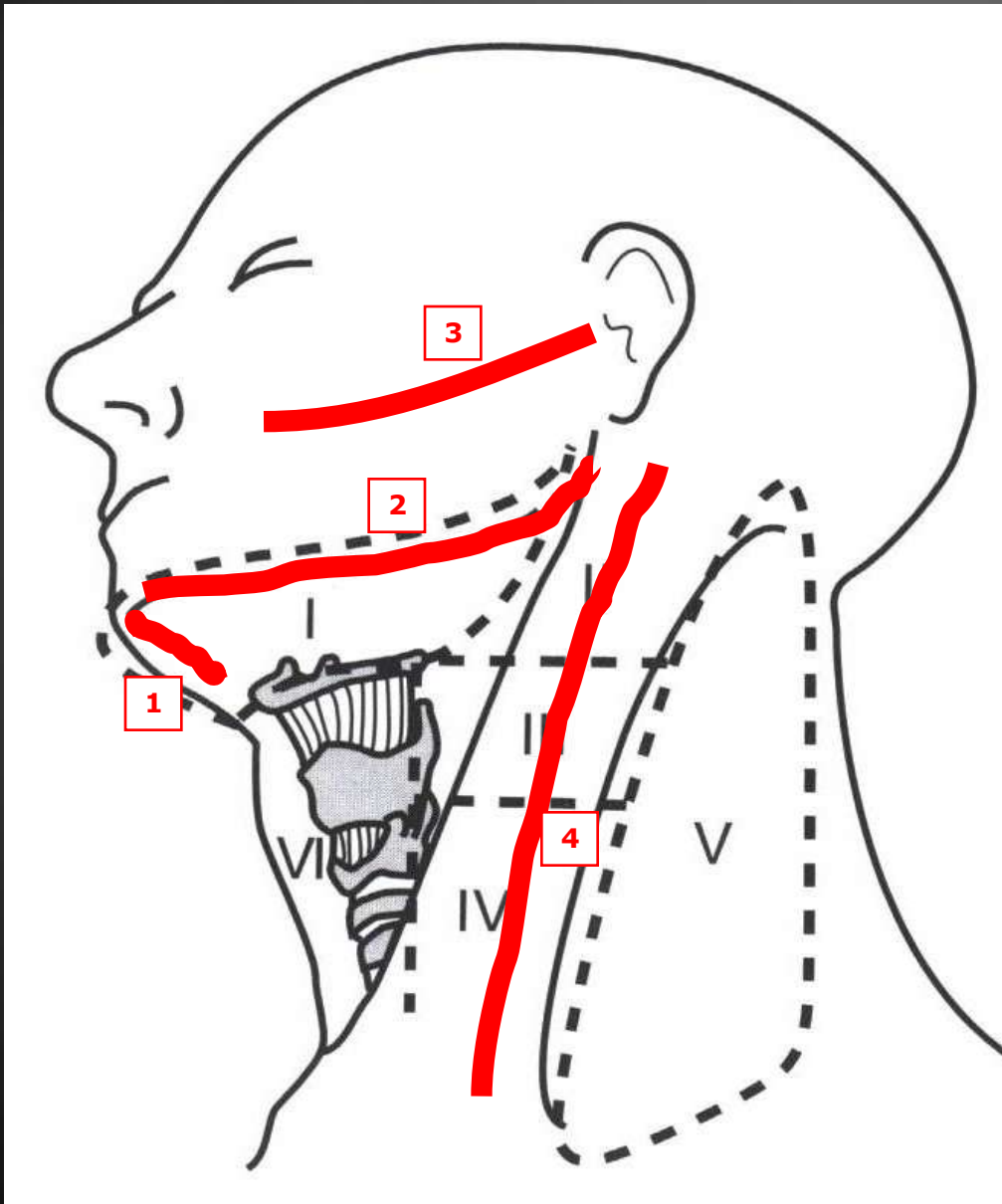

- Angle of jaw to scj
- Follow IJV

Sweep 4: deep cervical chain

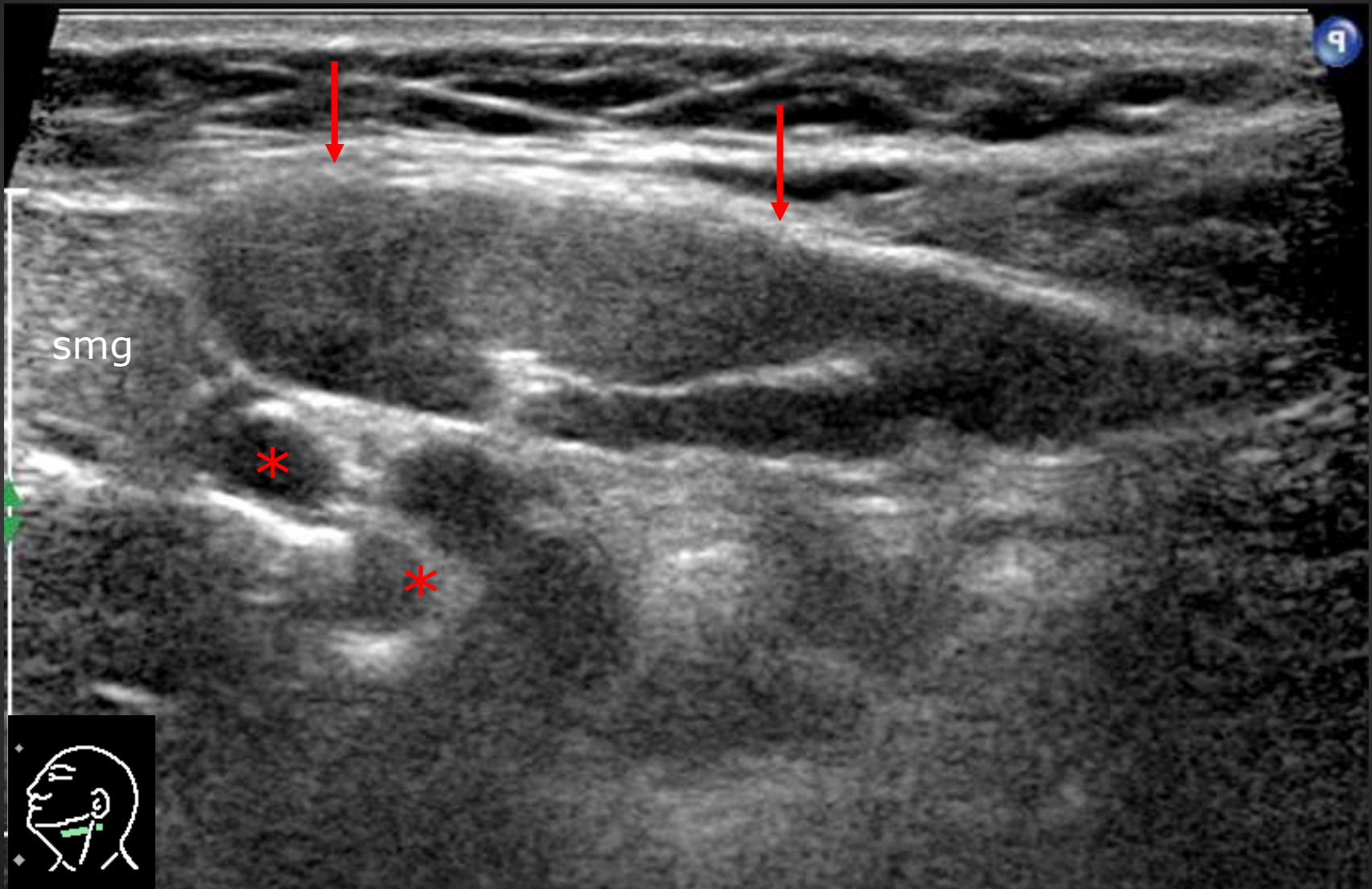

JDG node

Sweep 4: deep cervical chain



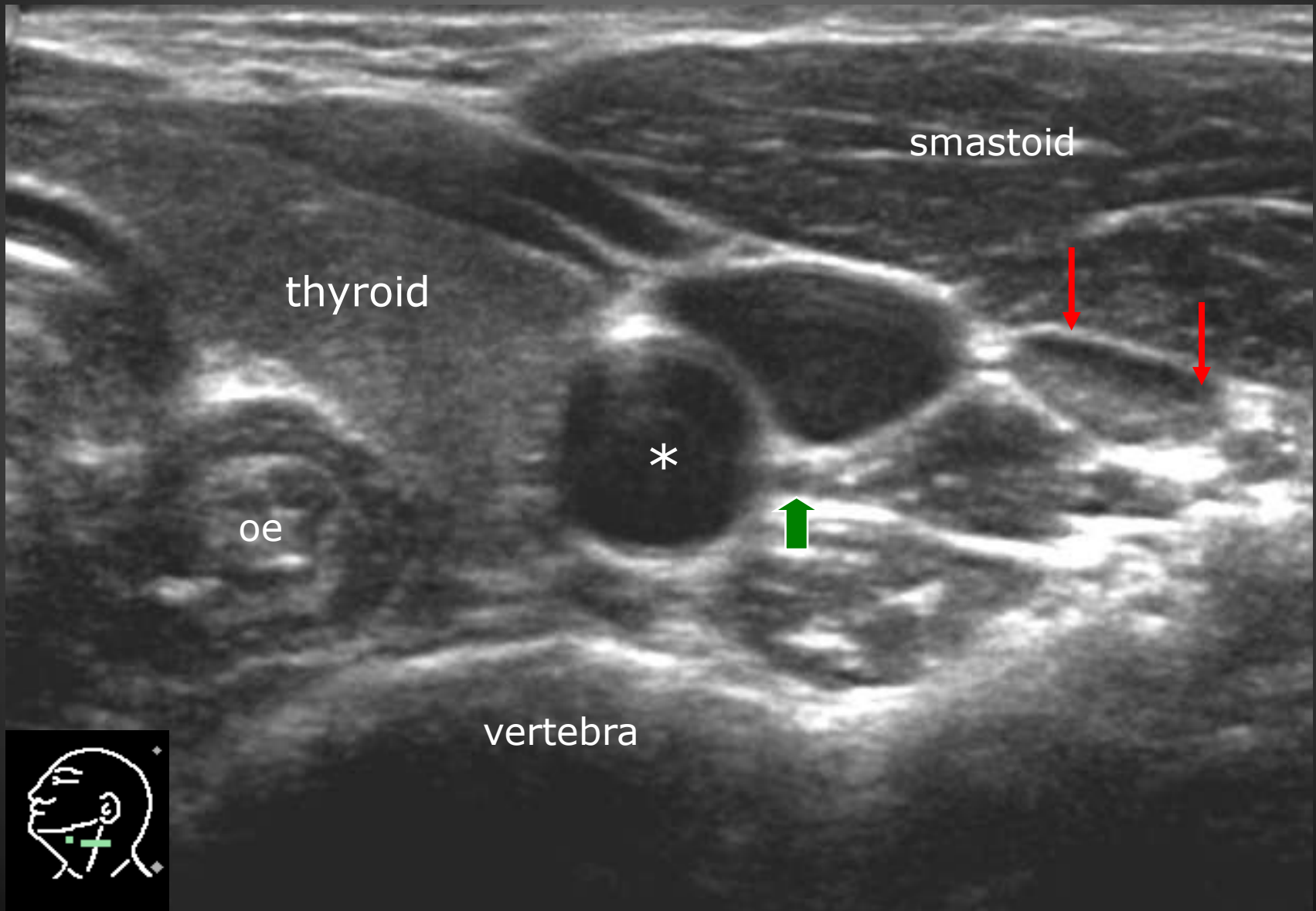

Sweep 4: deep cervical chain



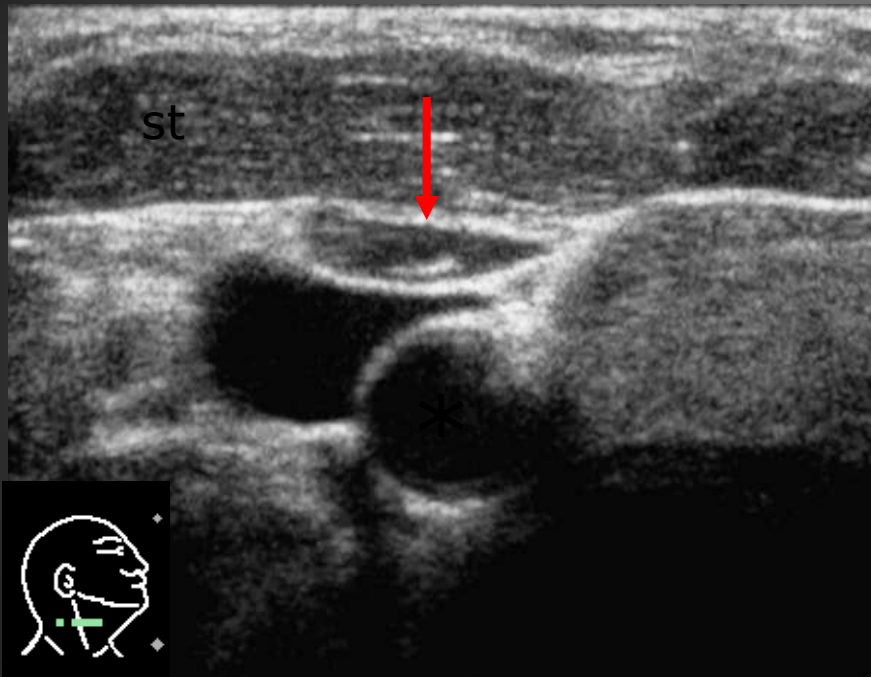

transverse



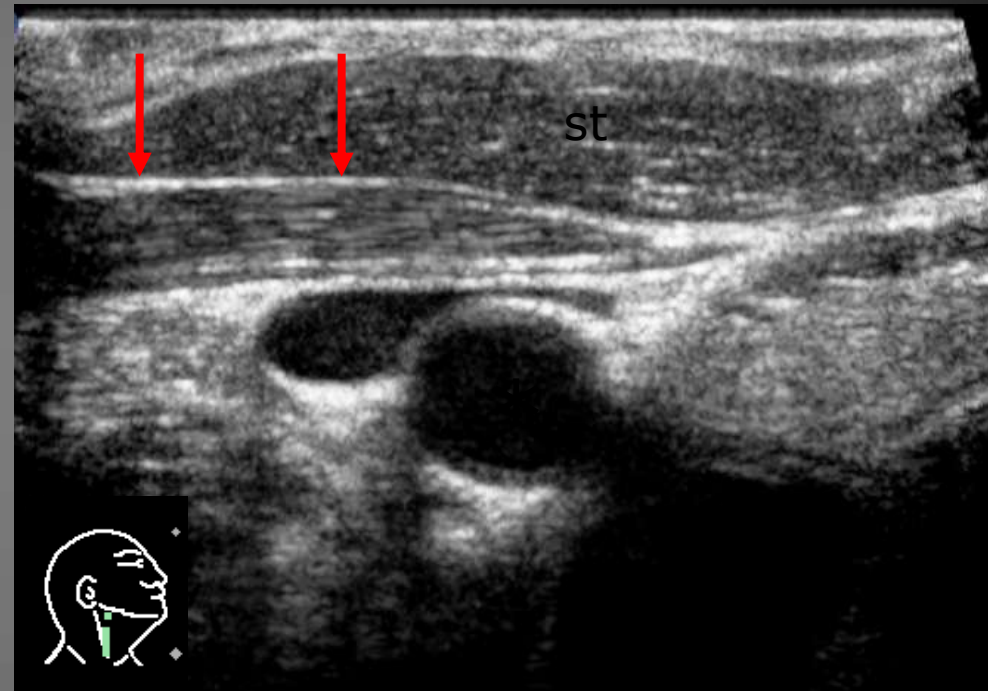

long

omohyoid

Sweep 5: transverse cervical

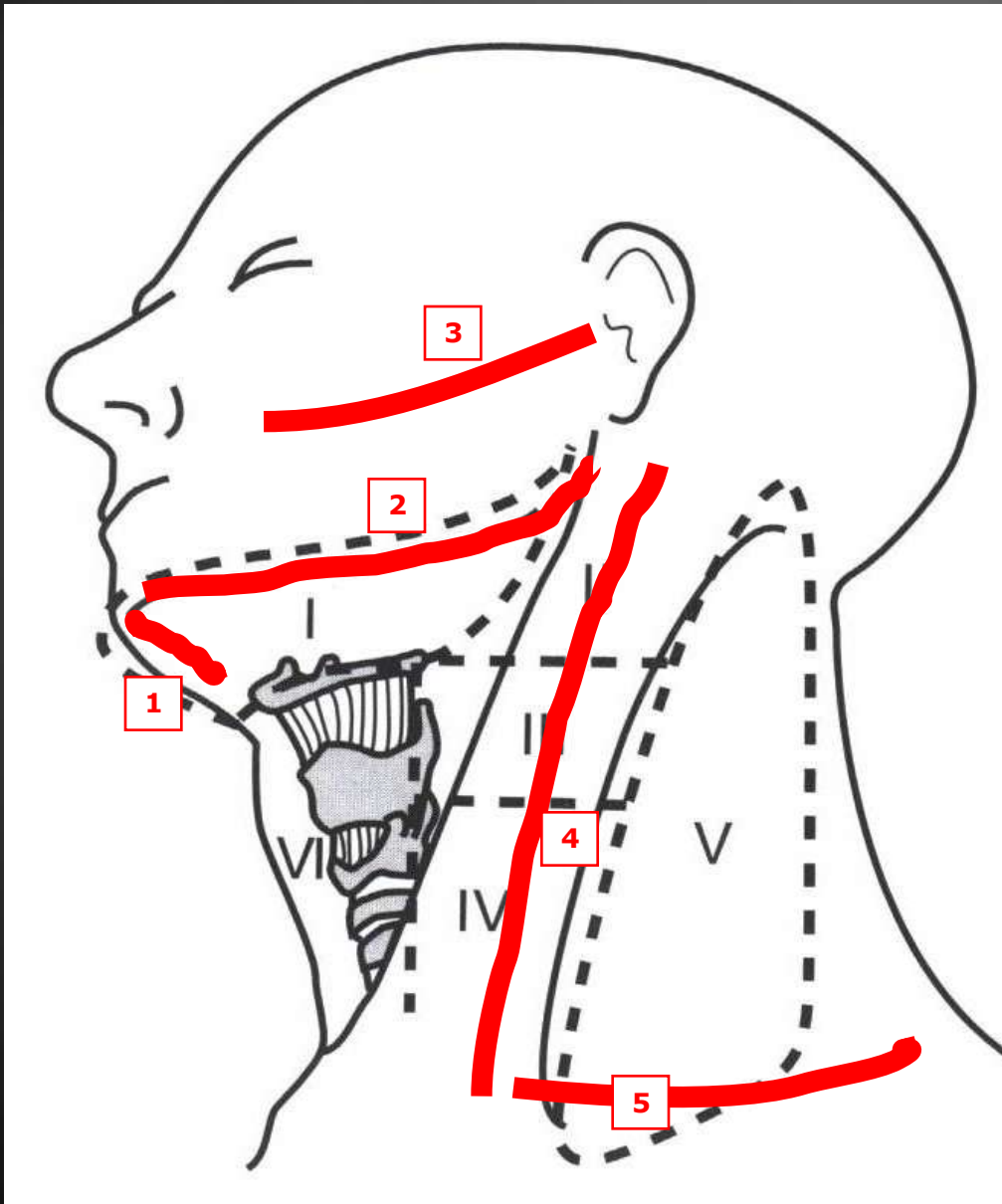

- Scj to acj
- Follow clavicle

Sweep 5: transverse cervical



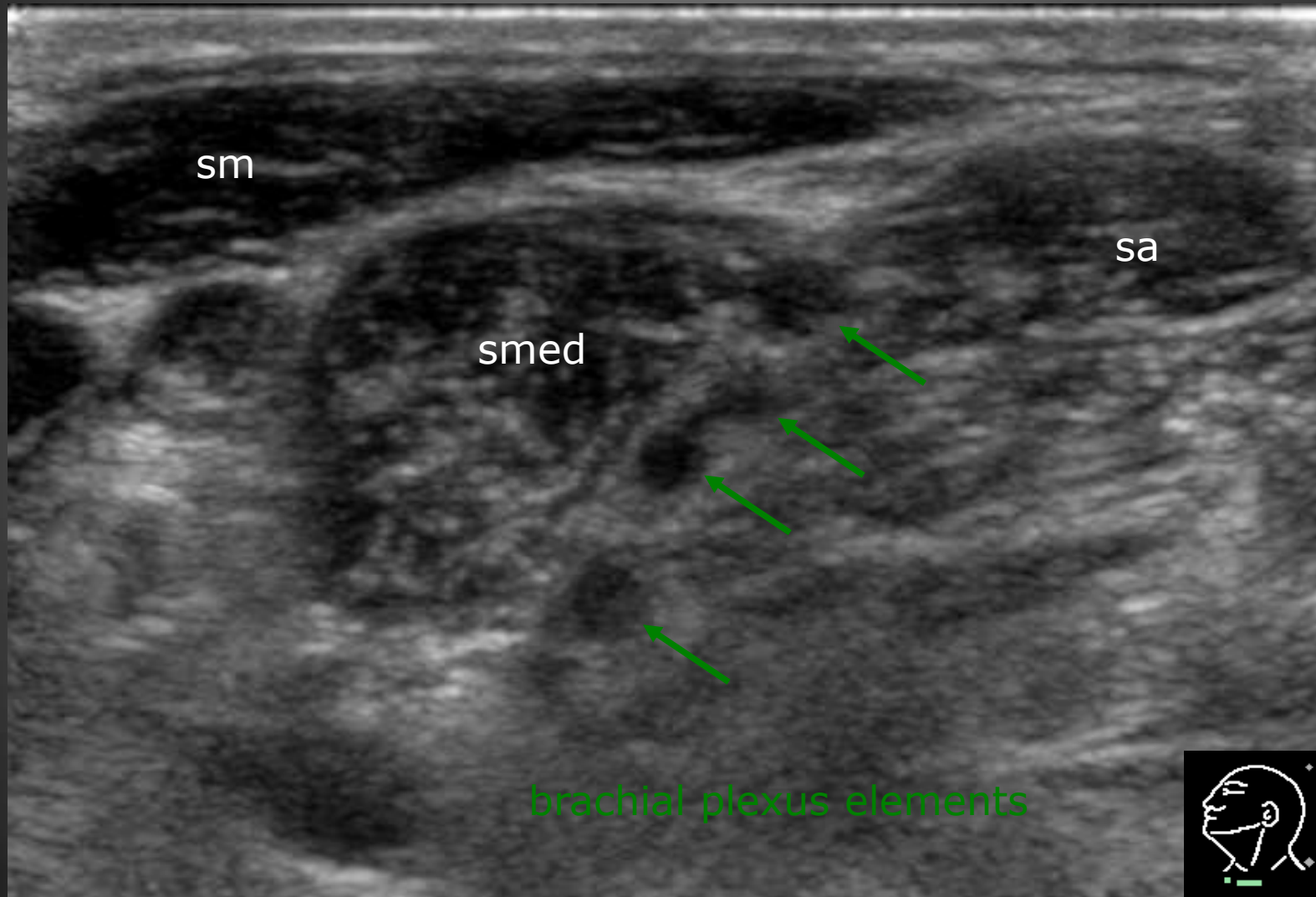

Sweep 5: transverse cervical



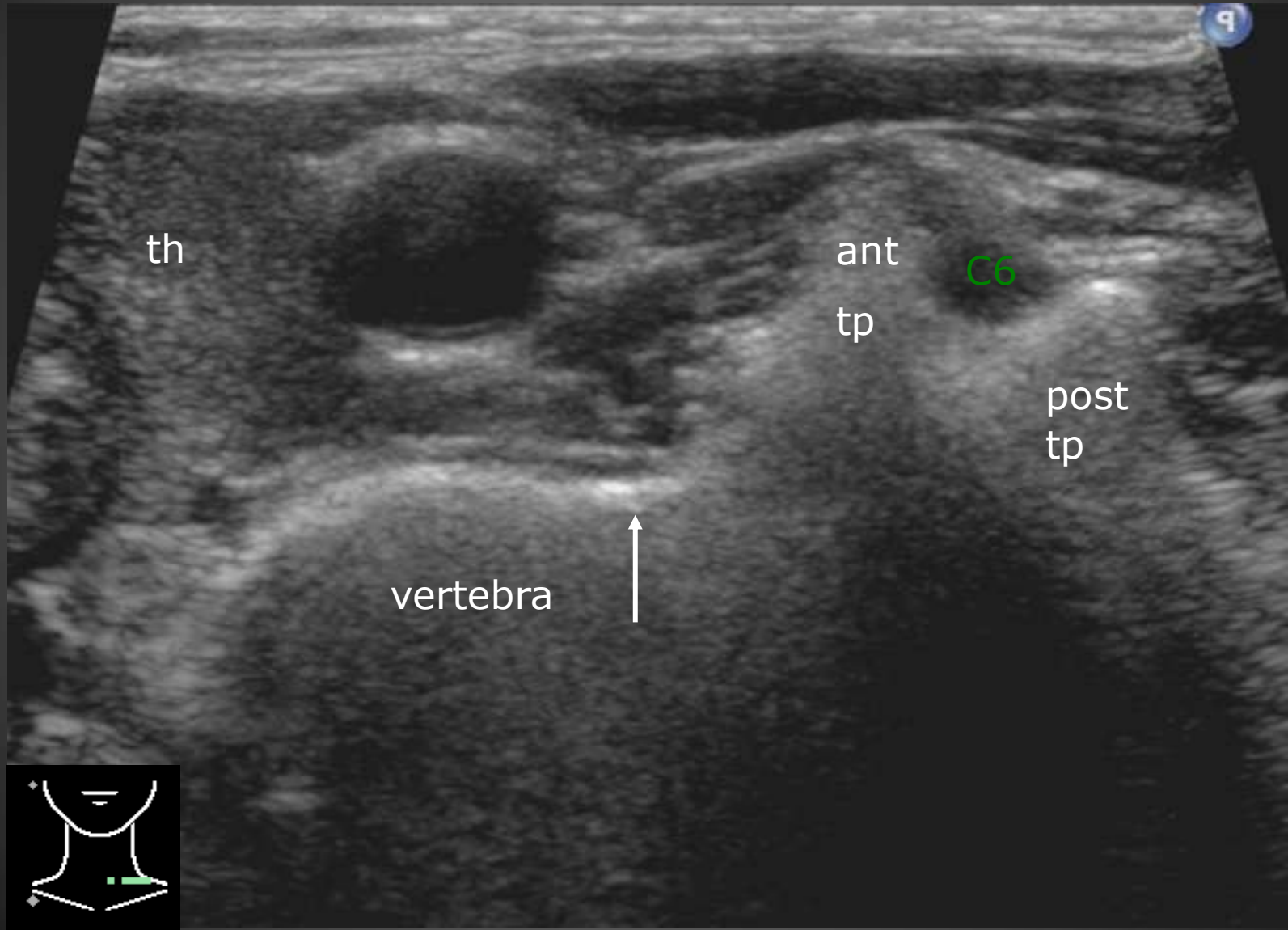

Sweep 5: transverse cervical

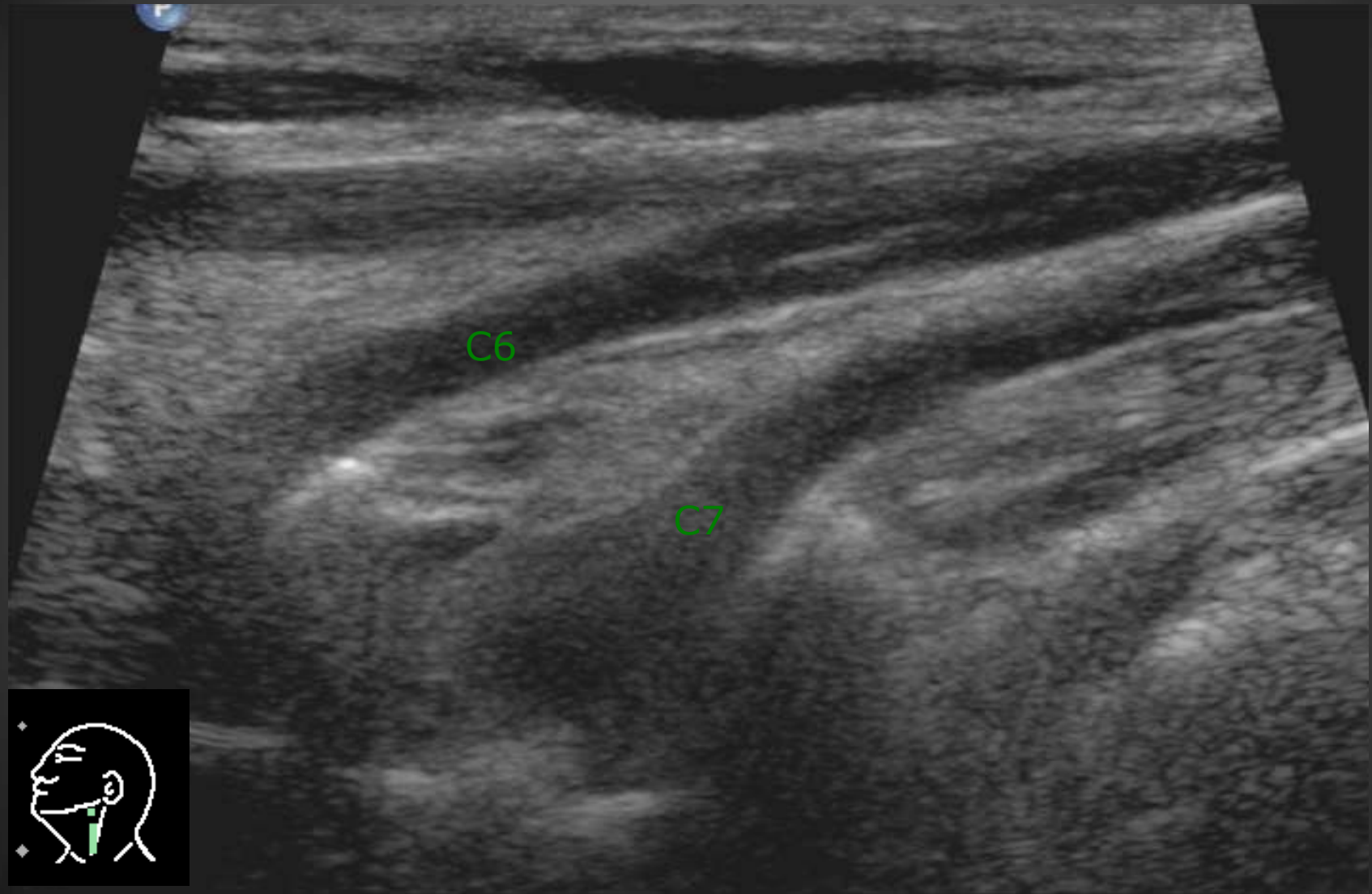

Sweep 6: posterior triangle

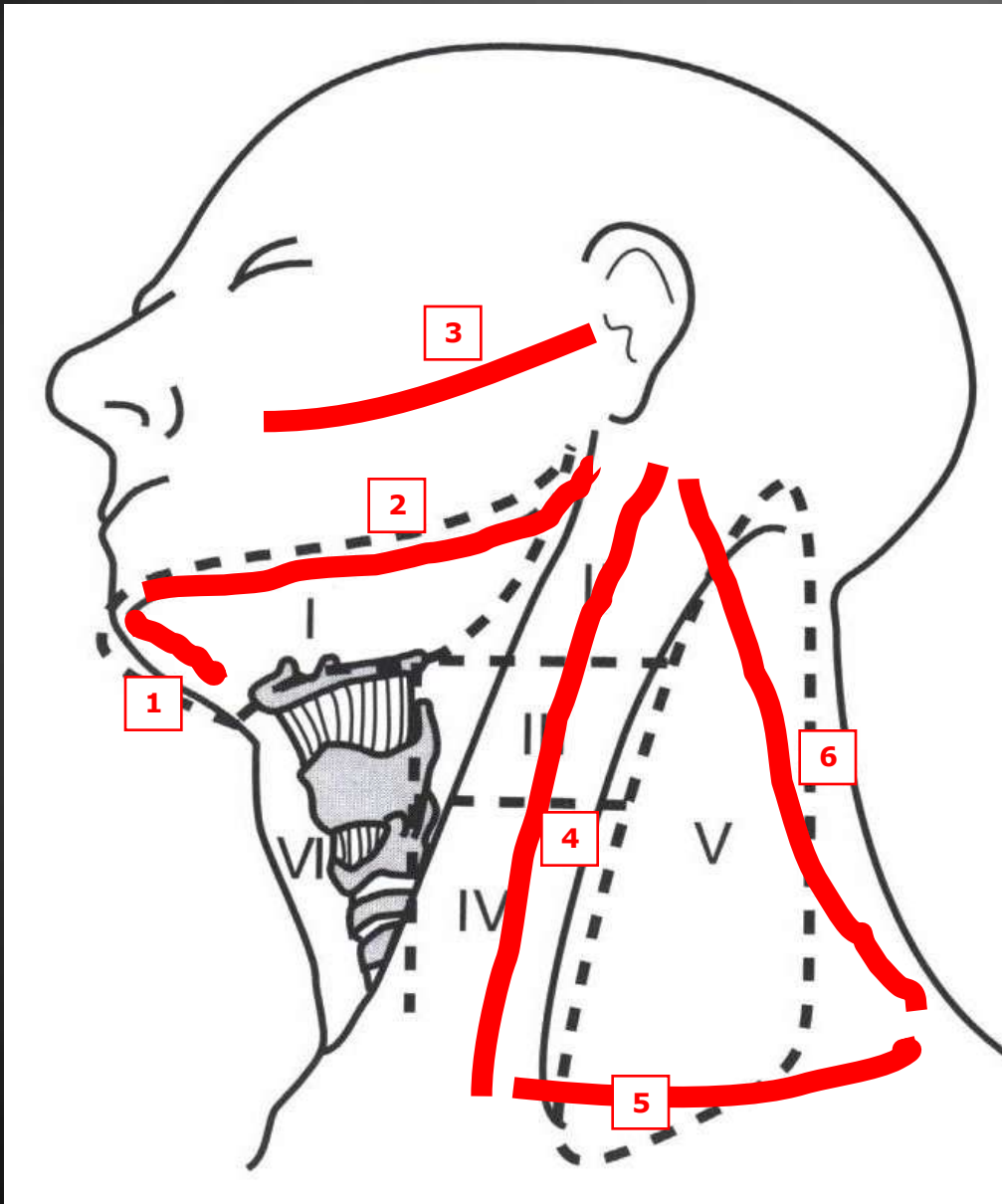

- Acj to mastoid tip
- Follow ant border trapezuis

Sweep 6: posterior triangle

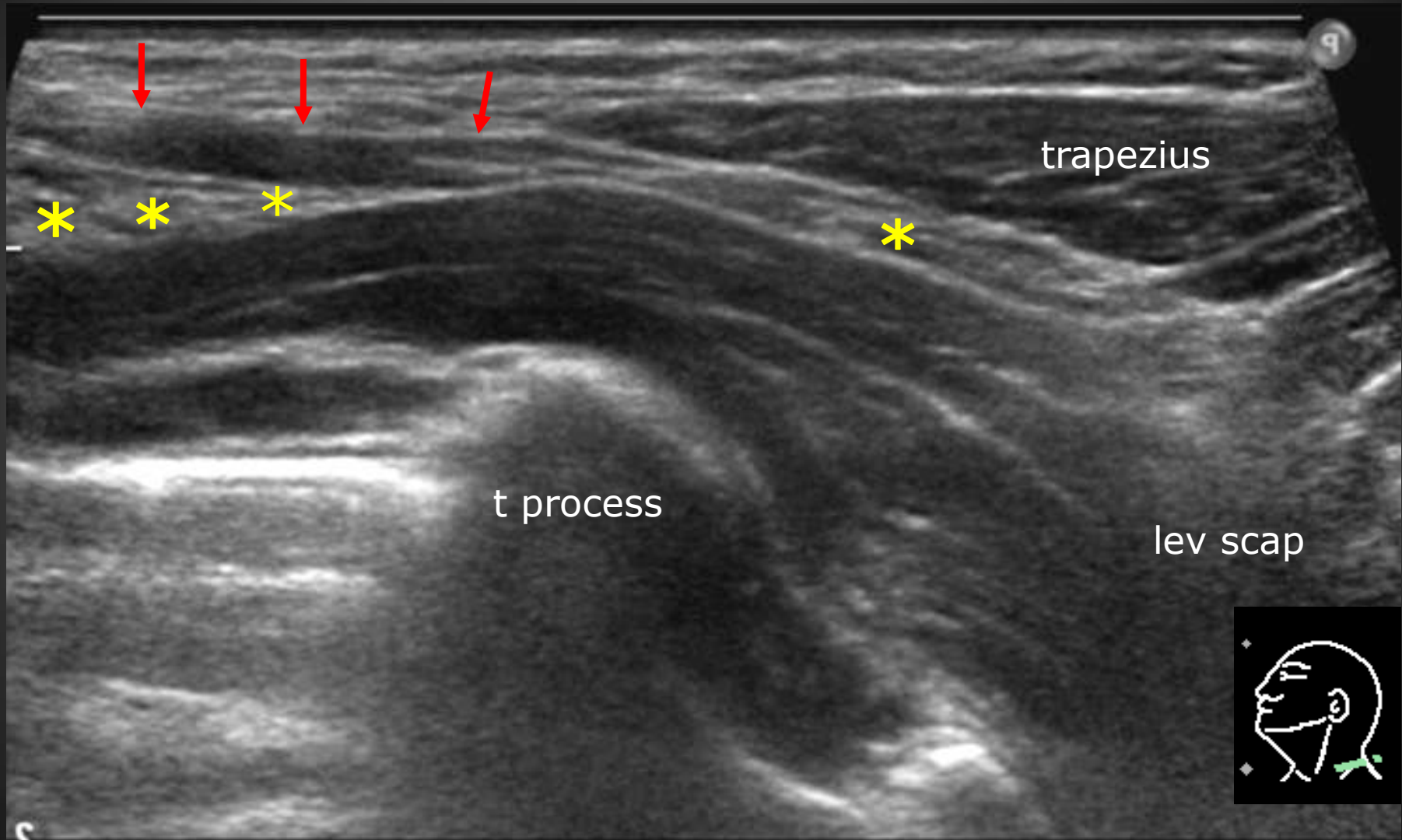

Sweep 7: anterior neck



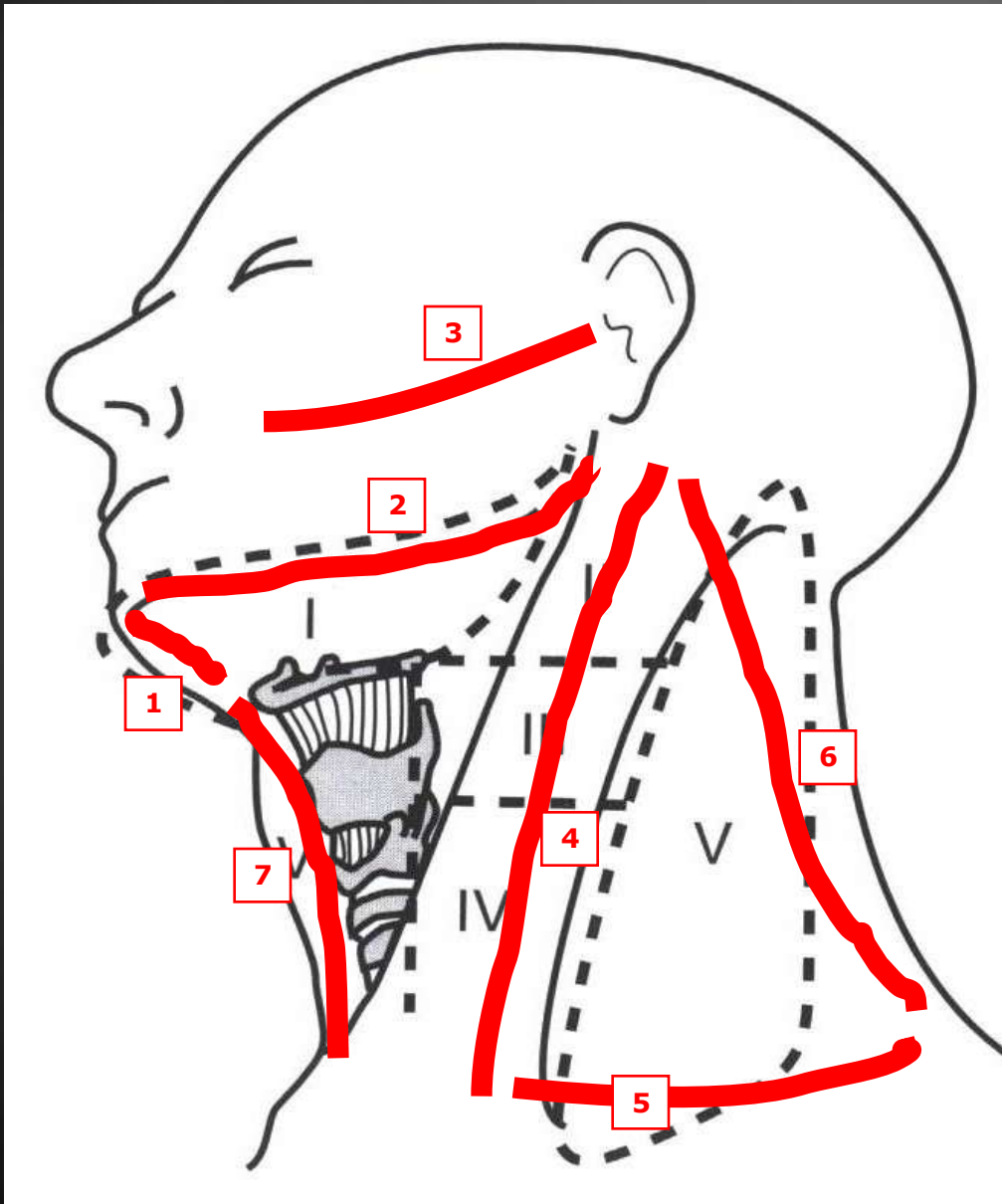

- Hyoid to sternal notch
- Larynx and thyroid

Sweep 7: anterior neck - anatomy

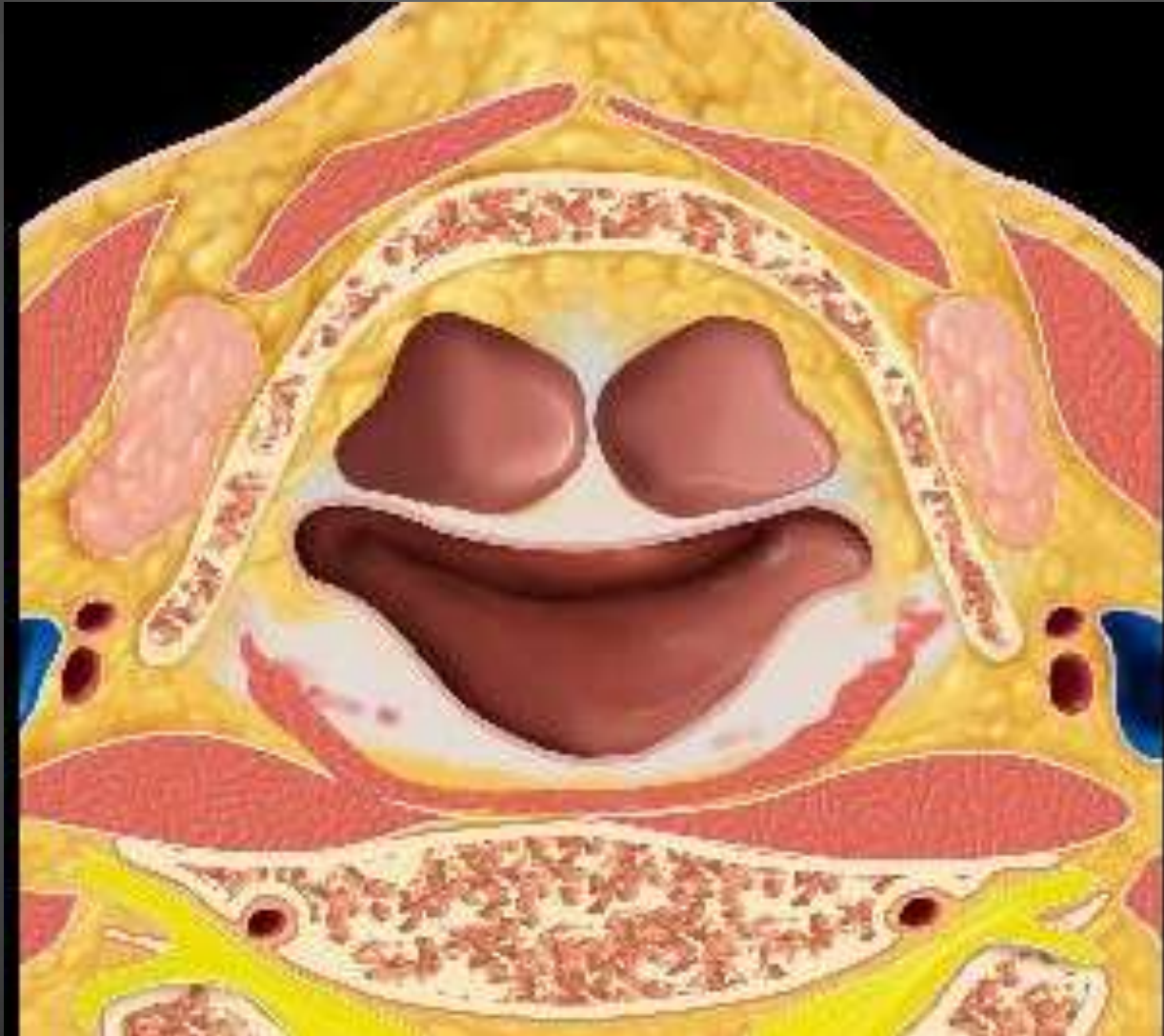

pre epiglottic fat

Sweep 7: anterior neck - anatomy



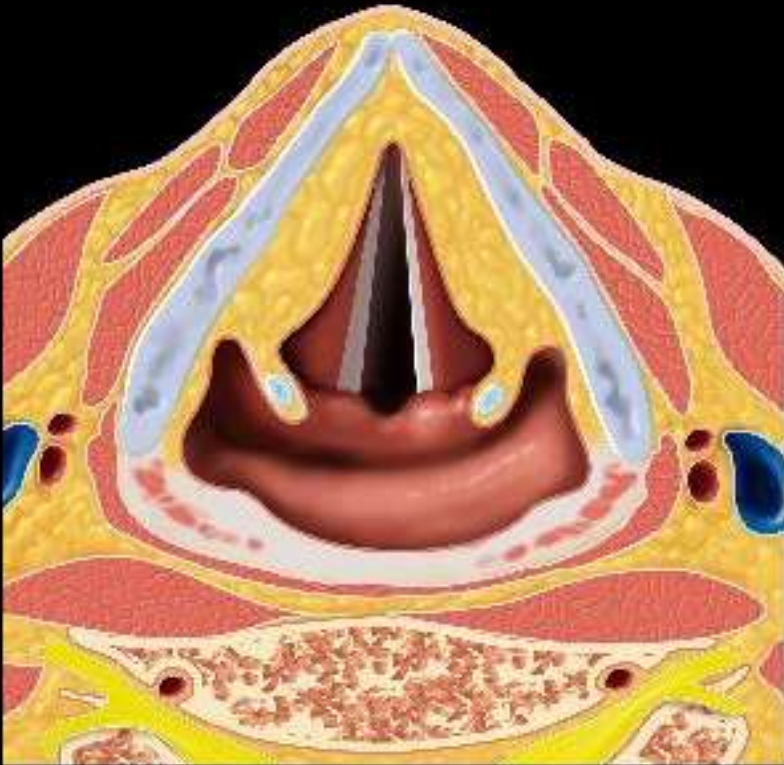

false vocal cords
paraglottic fat



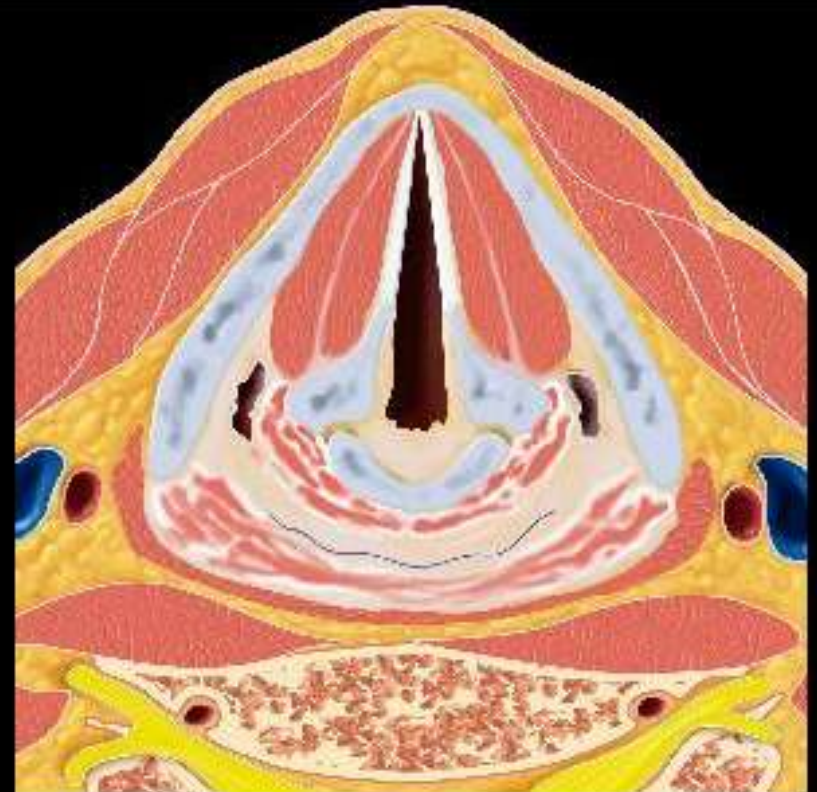

true vocal cords

Sweep 7: anterior neck - anatomy

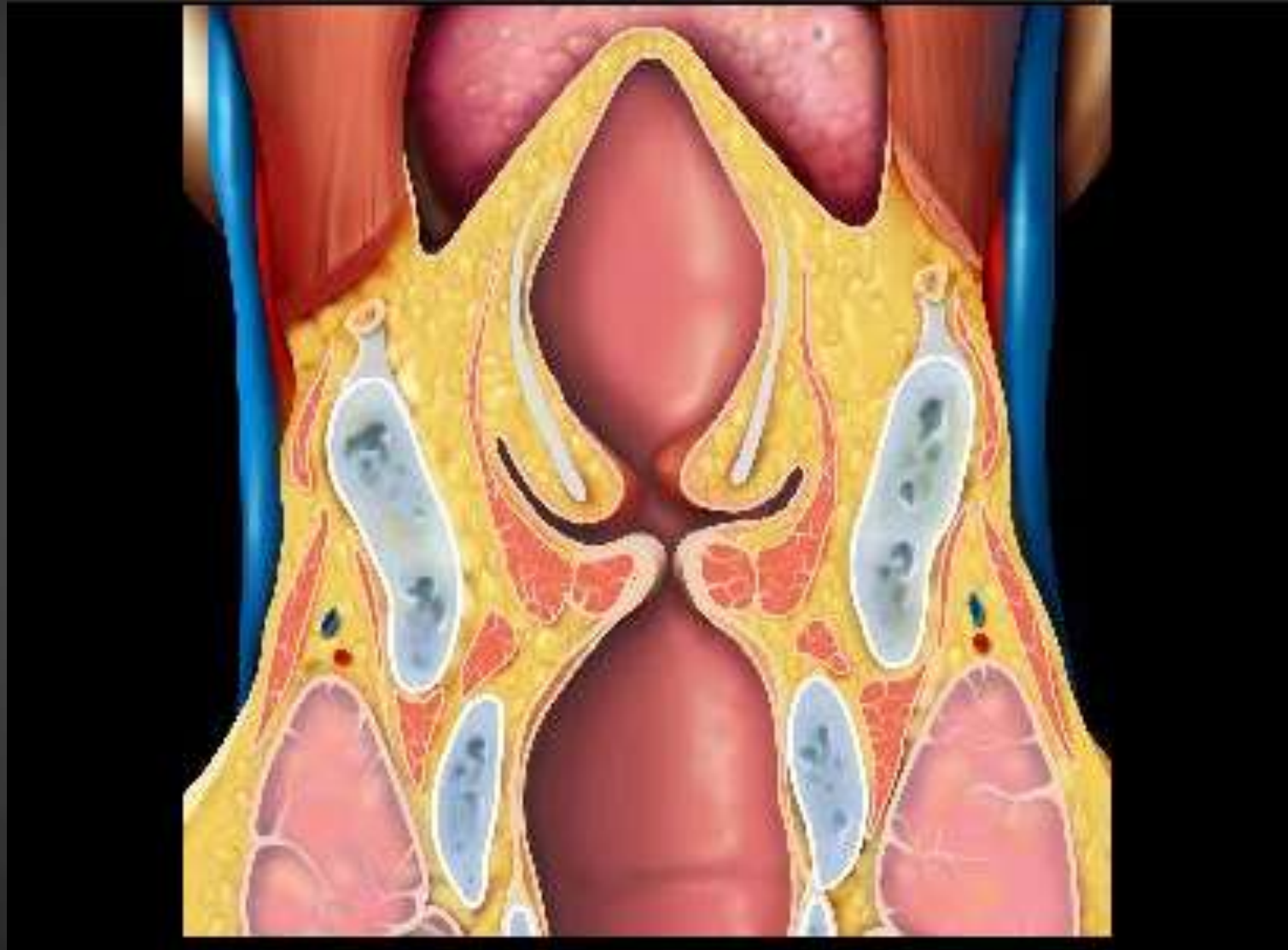

paraglottic fat

Sweep 7: anterior neck



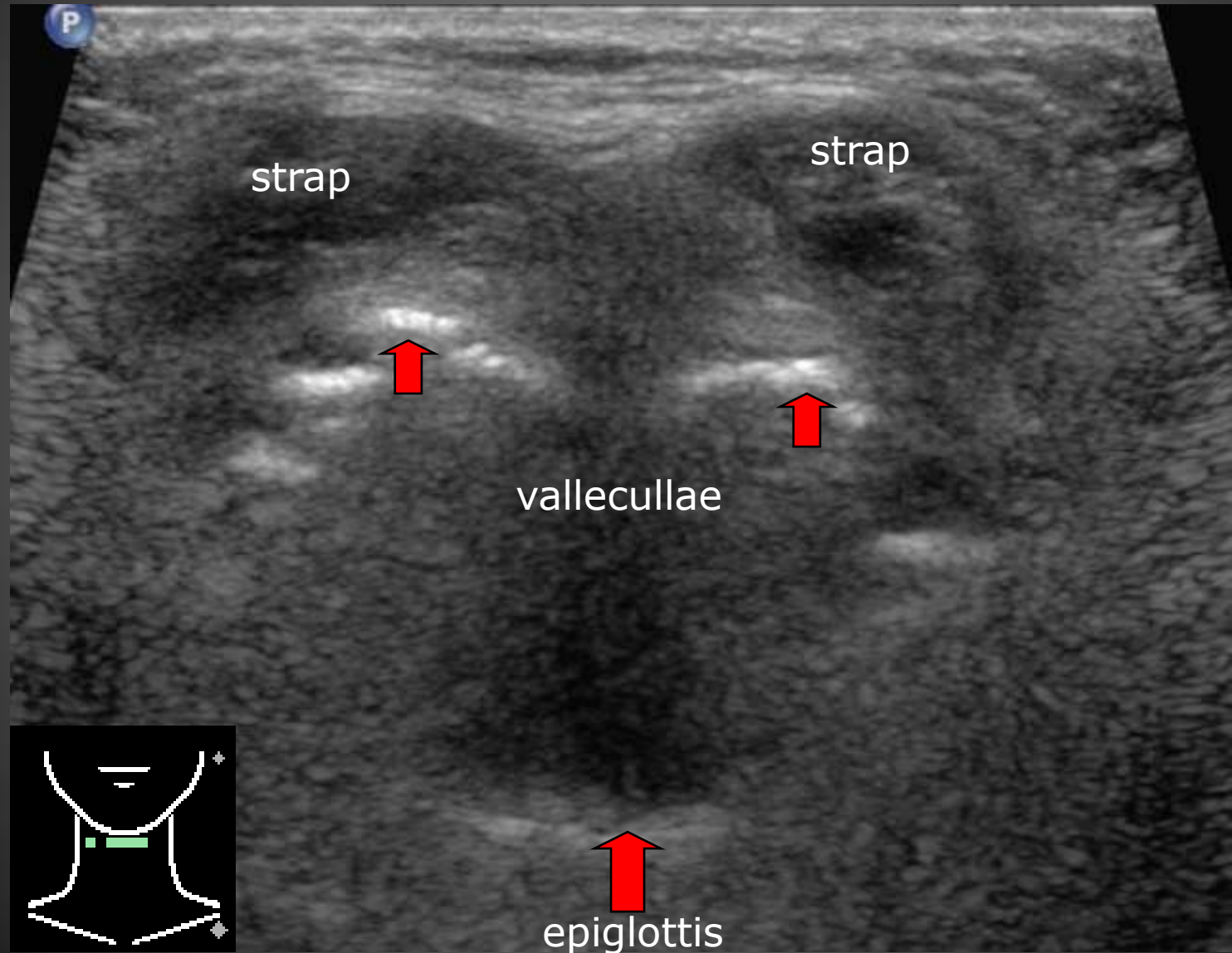

Sweep 7: anterior neck



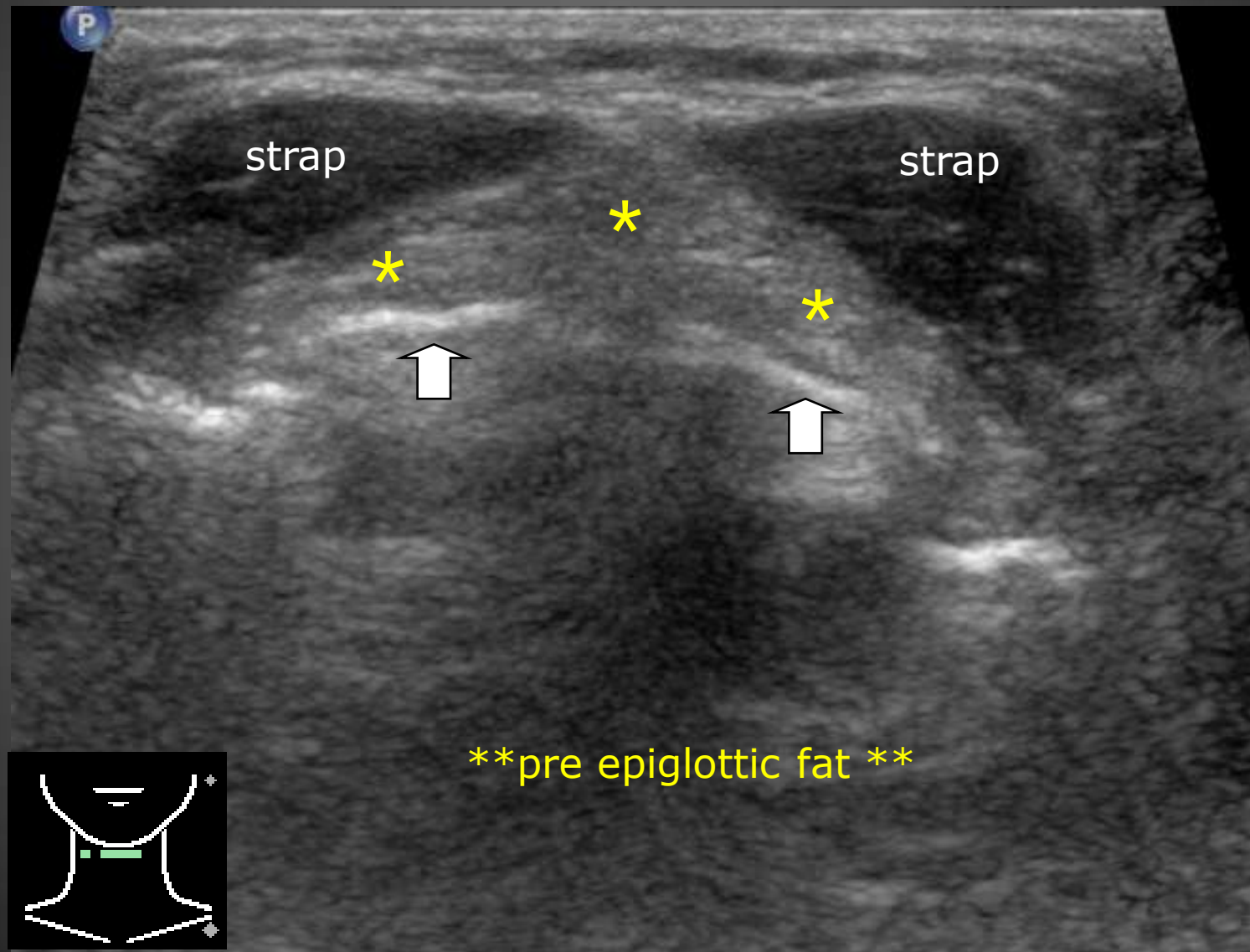

Sweep 7: anterior neck



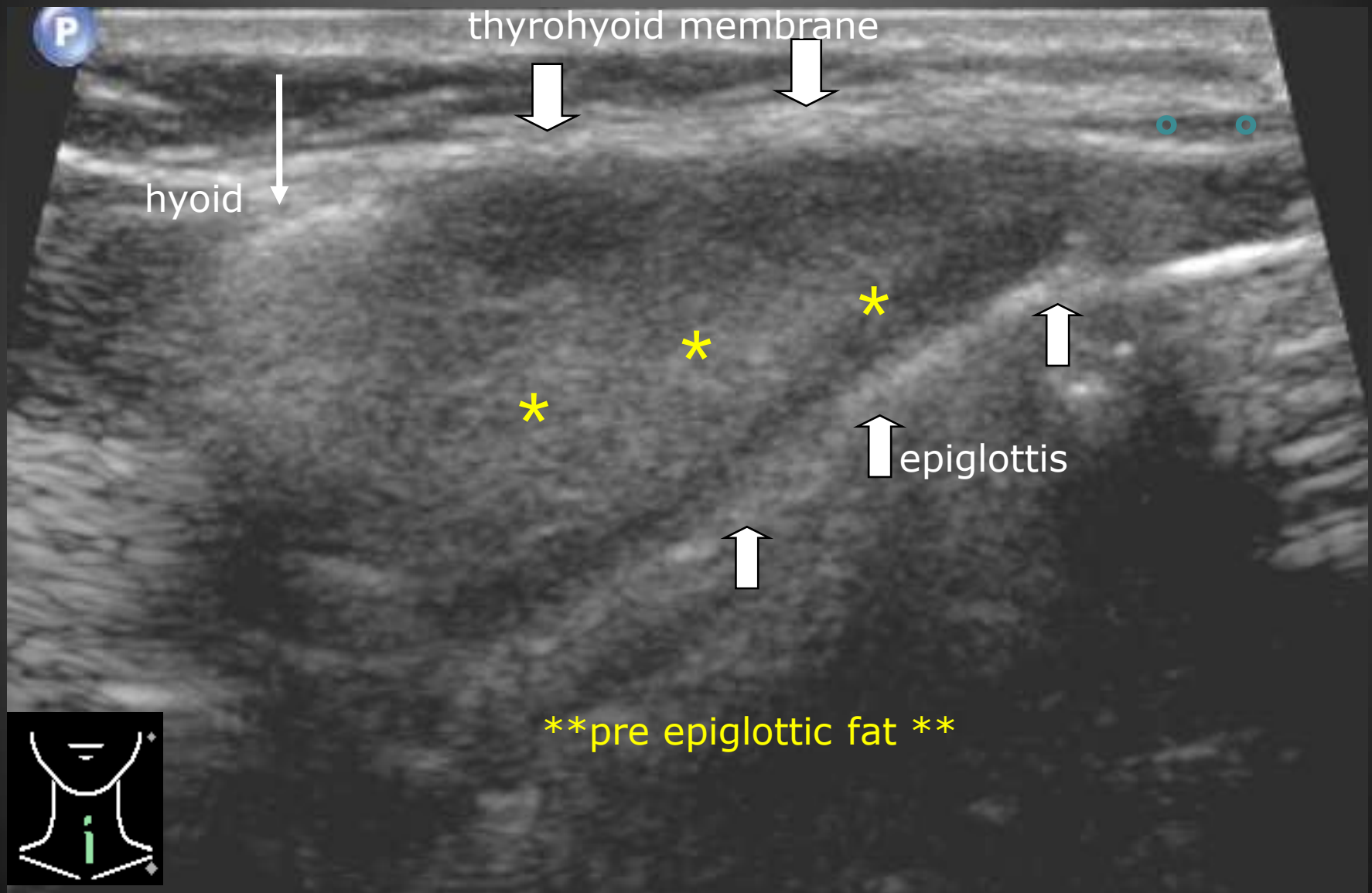

Sweep 7: anterior neck

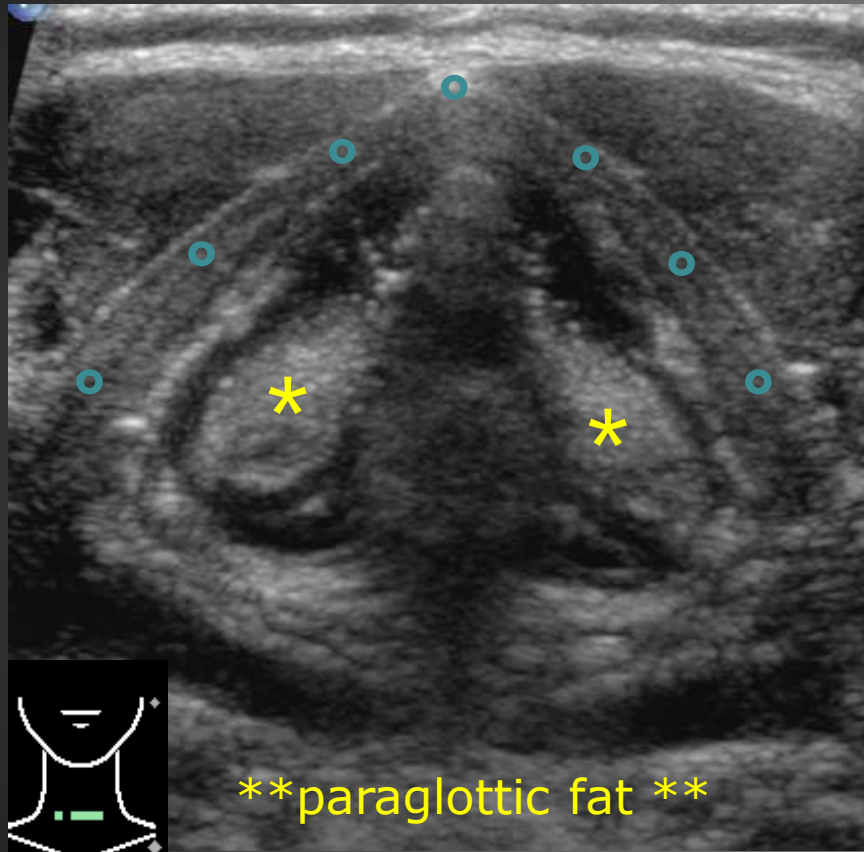

false vocal cords



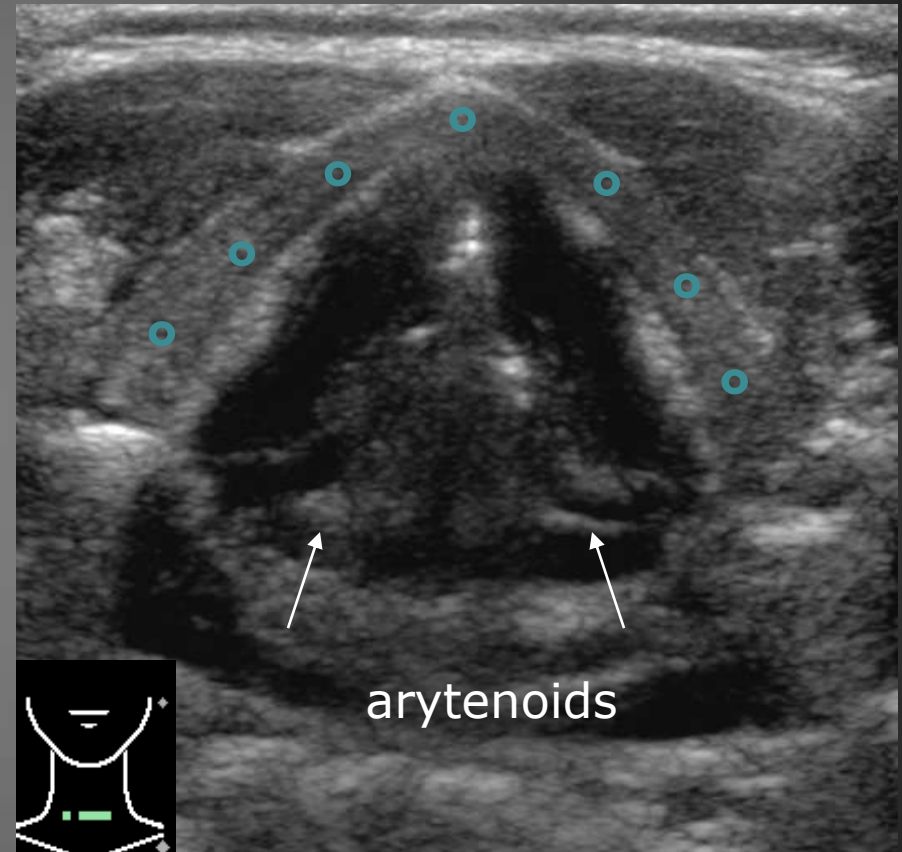

true vocal cords

Sweep 7: anterior neck



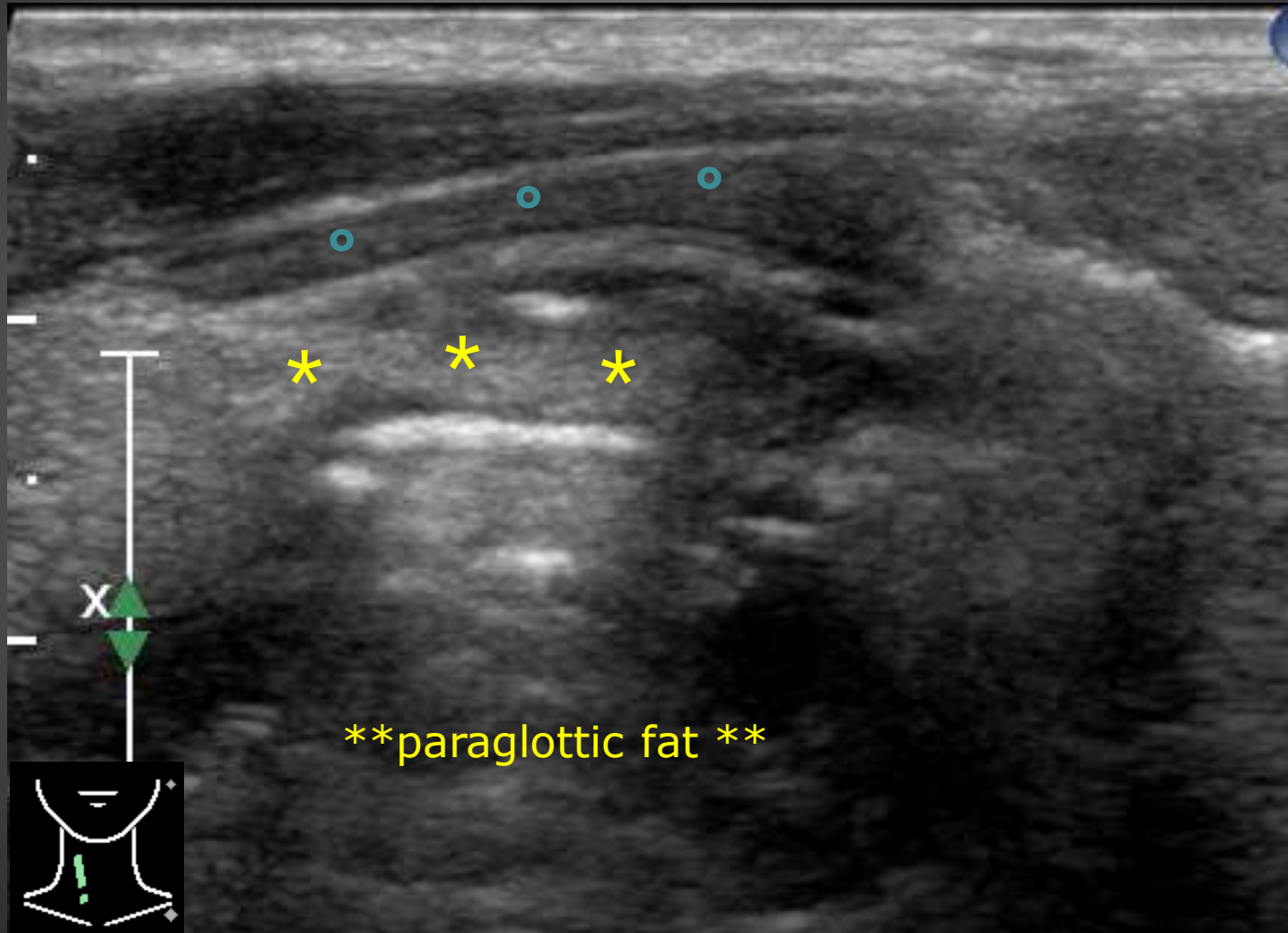

Ultrasound of the neck in 7 sweeps

